

# **Anatomical and physiological characters of the oral mucosa. Oral mucosa diseases etiology and classification.**

**Author: PhD Roman Ion**





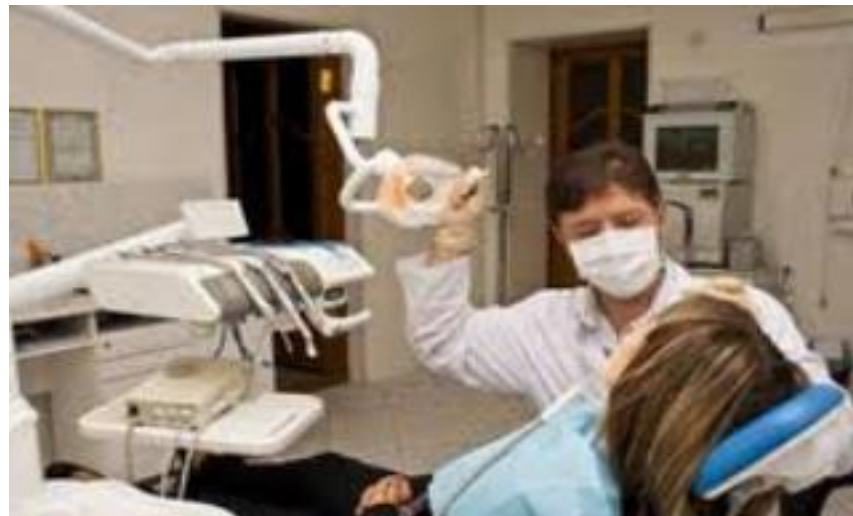

# INTRODUCTION

- The oral cavity is in many respects a very interesting part of the human body .
- Many different kind of tissue from the hardest teeth to the softest, the salivary glands are found therein.




# Oral mucous membrane

- The moist lining of the oral cavity that is in continuation with the exterior surface of skin on one end and esophagus on the other end is called the **oral mucosa** or **oral mucous membrane**



# Function of oral mucosa

1. It is **protective** mechanically against both compressive and shearing forces.
2. It provides **a barrier** to microorganisms , toxins and various antigens.
3. It has a role in **immunological defence**, both humoral and cell- mediated.

- 
4. Minor glands within the oral mucosa provide **lubrication** and **buffering** as well as secretion of some antibodies.
  5. The mucosa is richly innervated, providing input for **touch, proprioception, pain** and **taste**.
  6. **Reflexes** such as gagging, retching and salivating are initiated by receptors in the oral mucosa.



# Function of oral mucosa

Ten Cate's Oral Mucosa, Nanci, Elsevier, 2013

- Protection
- Sensation
- Secretion
- **Thermal regulation**

# Main parts of oral mucosa

- The oral cavity consists of **2 parts**:  
outer vestibule (bounded by **lips** and **cheek**) oral cavity proper (separated by alveolus bearing **teeth** and **gingiva**).
- Superiorly: **hard and soft palate**
- Inferiorly: **floor of mouth, base of tongue**
- Posteriorly: **tonsils**







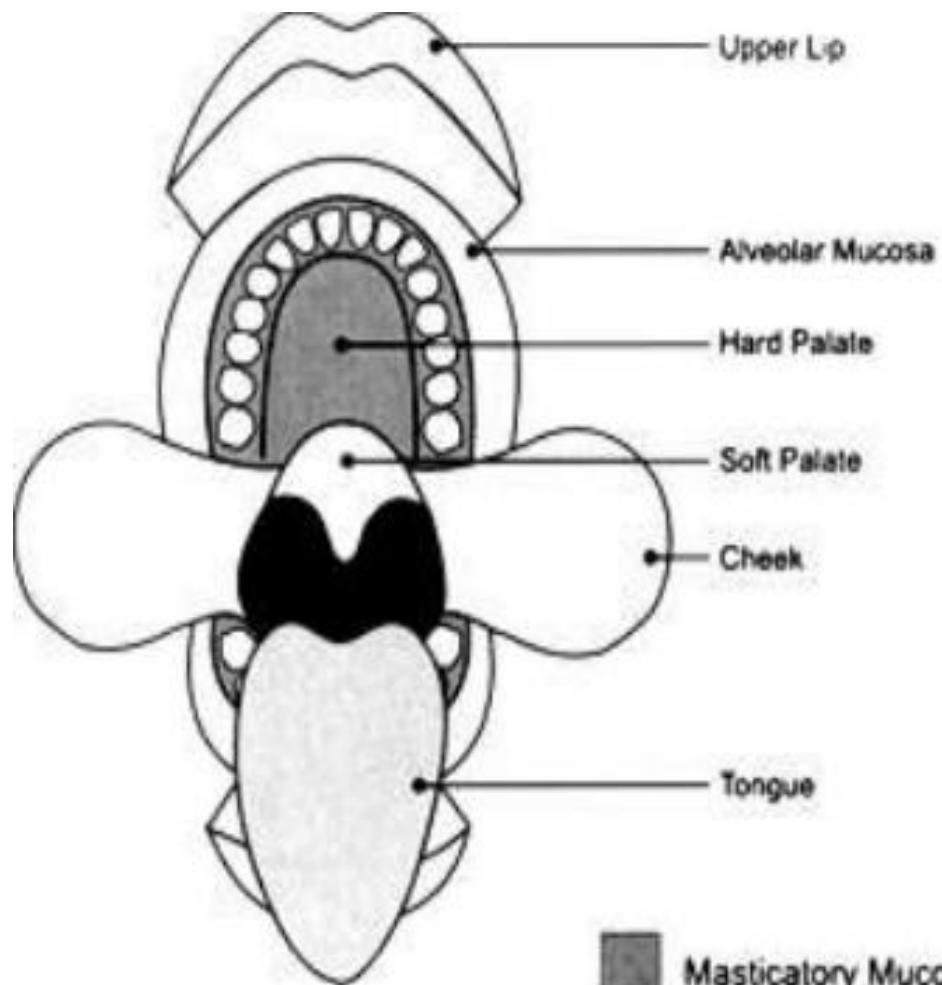

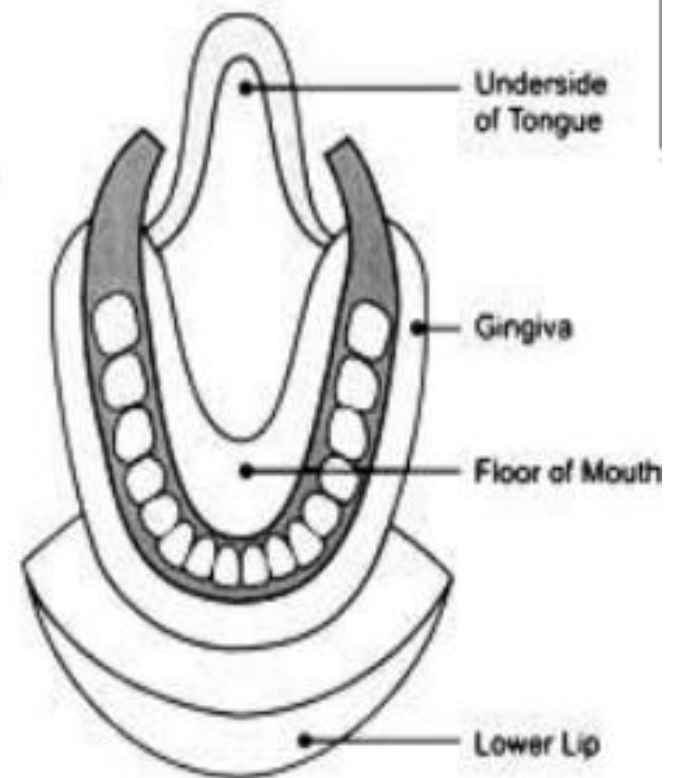

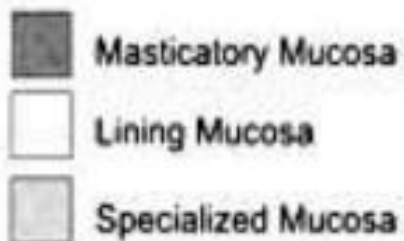

# Classification of oral mucosa

Based upon primary function served

1. Masticatory Mucosa (25%)
2. Lining Mucosa (Covers 60% of total area)
3. Specialised Mucosa (15%)



# Based upon keratinisation

## 1. Keratinised

- Orthokeratinized
- Parakeratinized

## 2. Non-keratinised




# Based upon Location

1. Buccal Mucosa.
2. Lingual Mucosa.
3. Palatal Mucosa.
4. Labial Mucosa.
5. Alveolar Mucosa

# Classification


Chandra (1 January 2004). *Textbook of Dental and Oral Histology and Embryology with MCQs*


- Oral mucosa can be divided into three main categories based on function and histology:
  1. **Masticatory mucosa (25%)**,  
keratinized stratified squamous epithelium,  
found on the dorsum of the tongue, hard palate and attached gingiva.



2. Lining mucosa (60%),  
**nonkeratinized** stratified squamous  
epithelium, found almost everywhere else  
in the oral cavity, including the:

a. **Buccal mucosa** refers to the inside  
lining of the cheeks and floor of the mouth  
and is part of the lining mucosa

- 
- b. **Labial mucosa** refers to the inside lining of the lips and is part of the lining mucosa.
  - c. **Alveolar mucosa** refers to the lining between the buccal and labial mucosae. It is a brighter red, smooth and shiny with many blood vessels, and is not connected to underlying tissue by rete pegs



3. **Specialized mucosa (15%)**, specifically in the regions of the taste buds on lingual papillae on the dorsal surface of the tongue that contains nerve endings for general sensory reception and taste perception



# Structure of Oral Mucosa

- Epithelium
- Lamina Propria.
- Submucosa



Keratin layer  
Granular layer

Prickle layer

Basal layer  
Papillary layer

Dense fibrous  
layer

Submucosa

Oral epithelium  
Basement  
membrane

Lamina propria

Oral Mucosa  
(and underlying tissues)



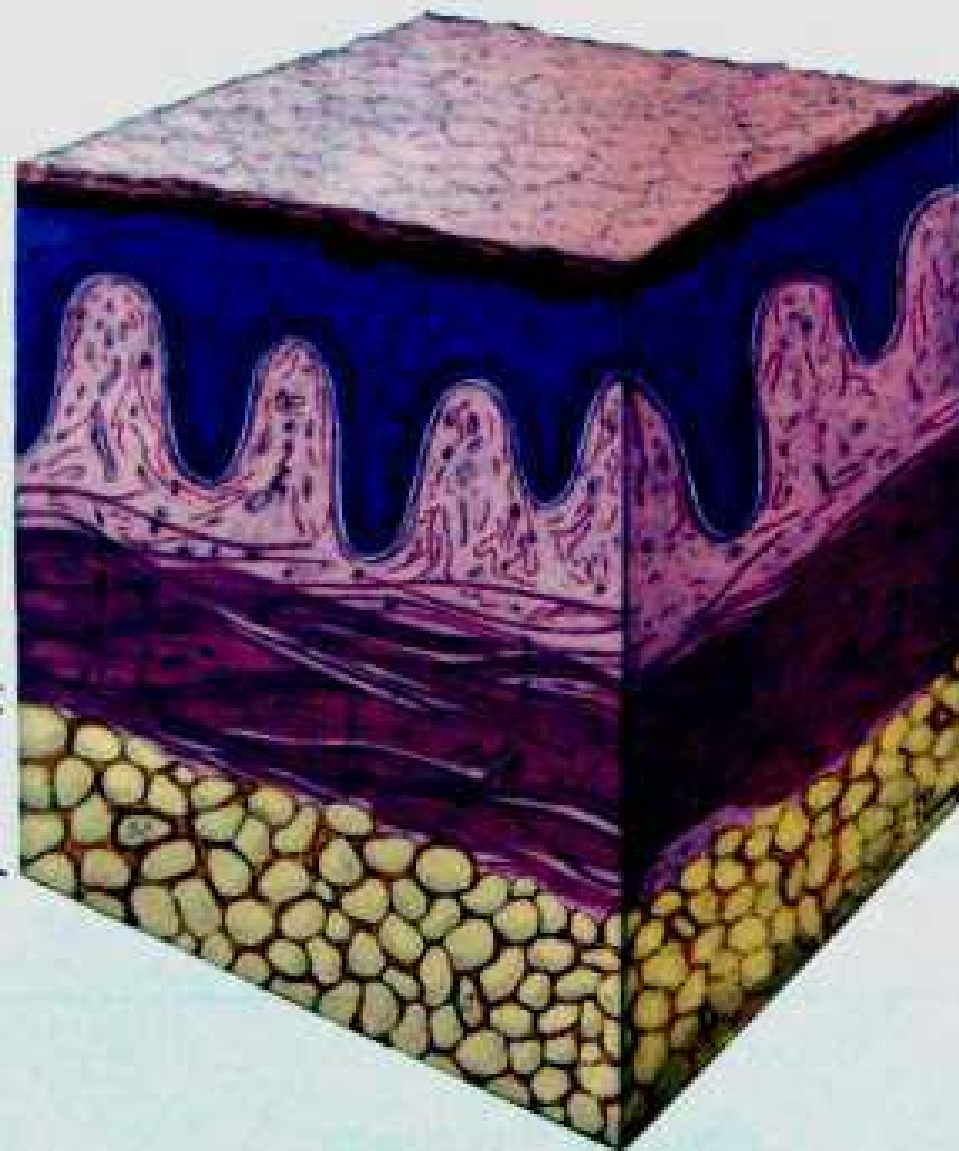

# Epithelium

- Epithelium of the oral mucosa is stratified squamous
- It may be
  1. Keratinized
  2. Non keratinized epithelium





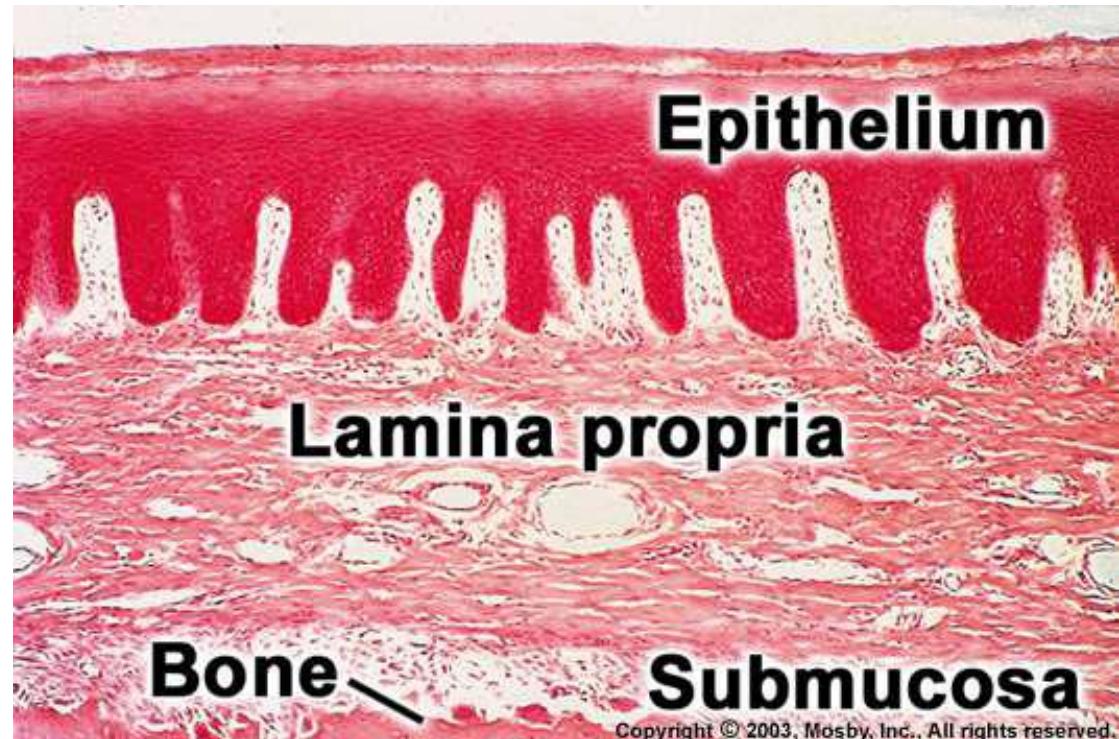

# Keratinized layer

- Ortho keratinized
- Para keratinized

# **keratinisation and nonkeratinization**

Keratinisation:

Inflexible, tough, resistant to abrasion and tightly bound to lamina propria. The mucosal surface results from formation of a surface layer of keratin and process of maturation is called keratinisation or cornification.

Shows 4 stratae: Stratum basale, Stratum spinosum, Stratum granulosum, Stratum corneum.

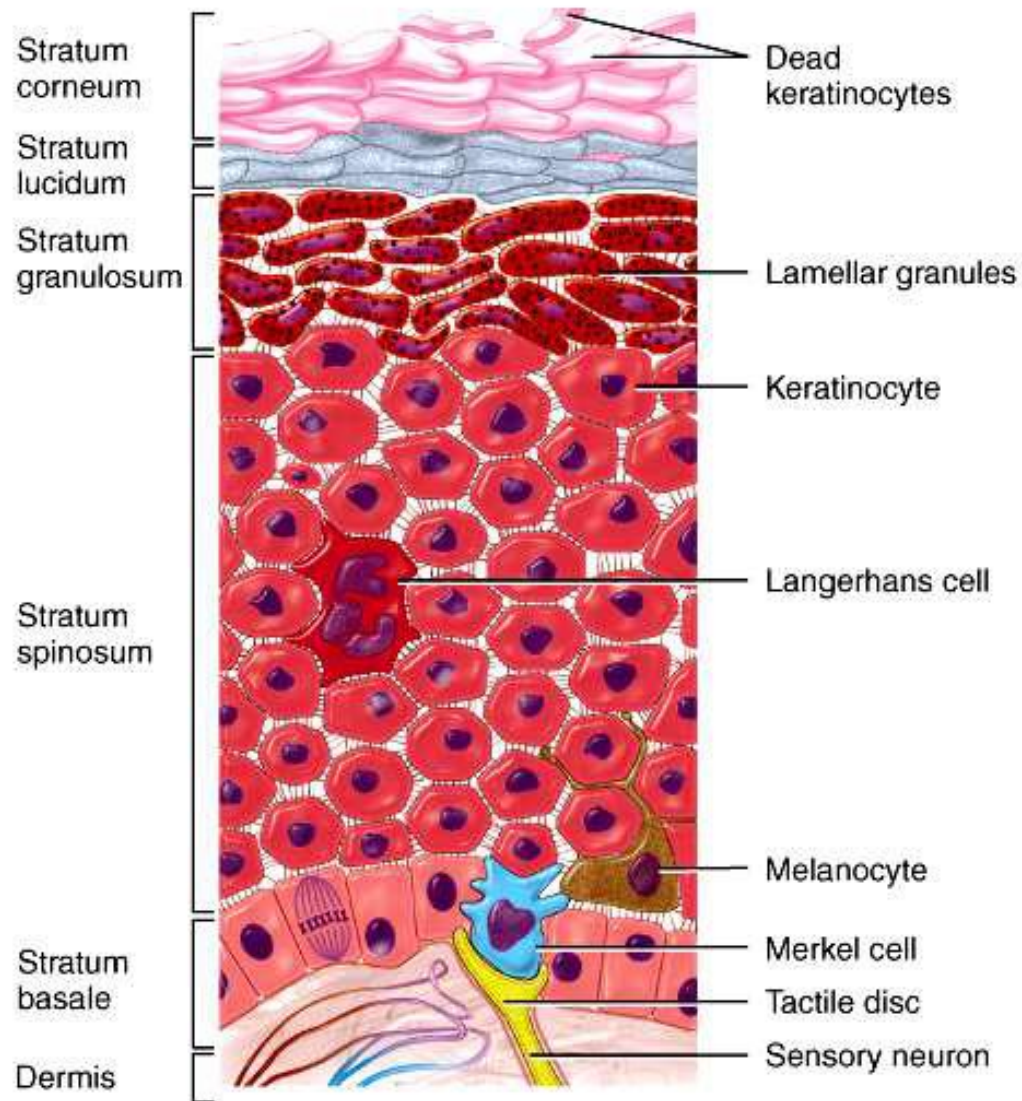

**Lip - H&E**  
**prolabium**



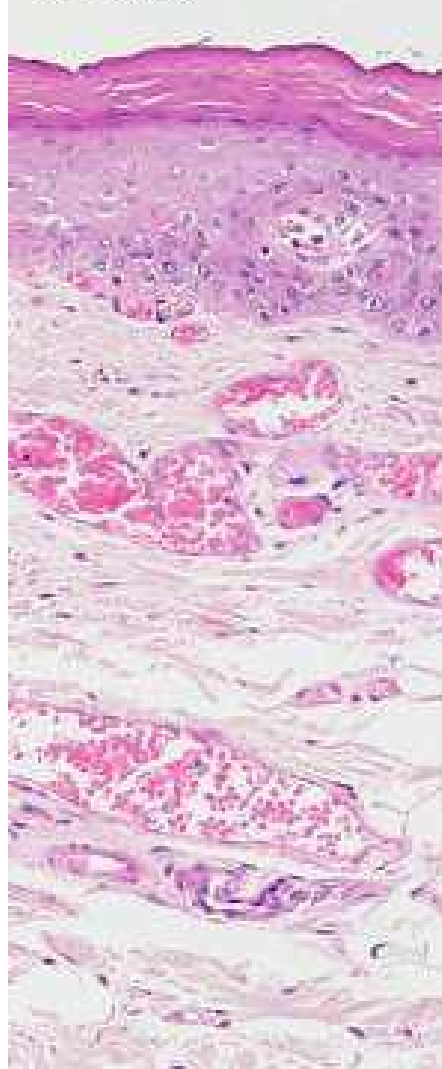

**oral mucosa**



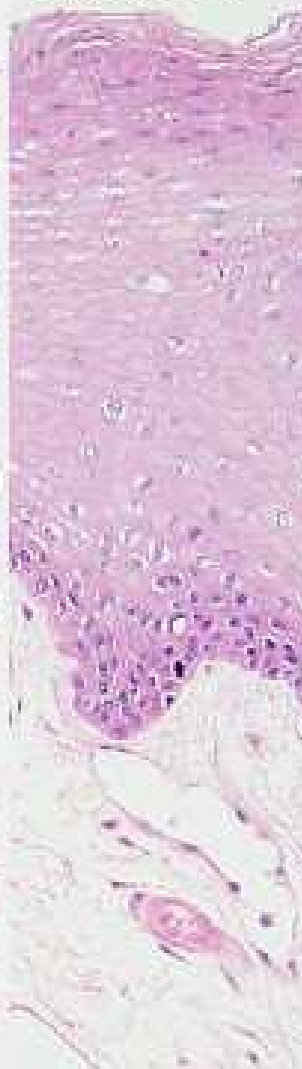

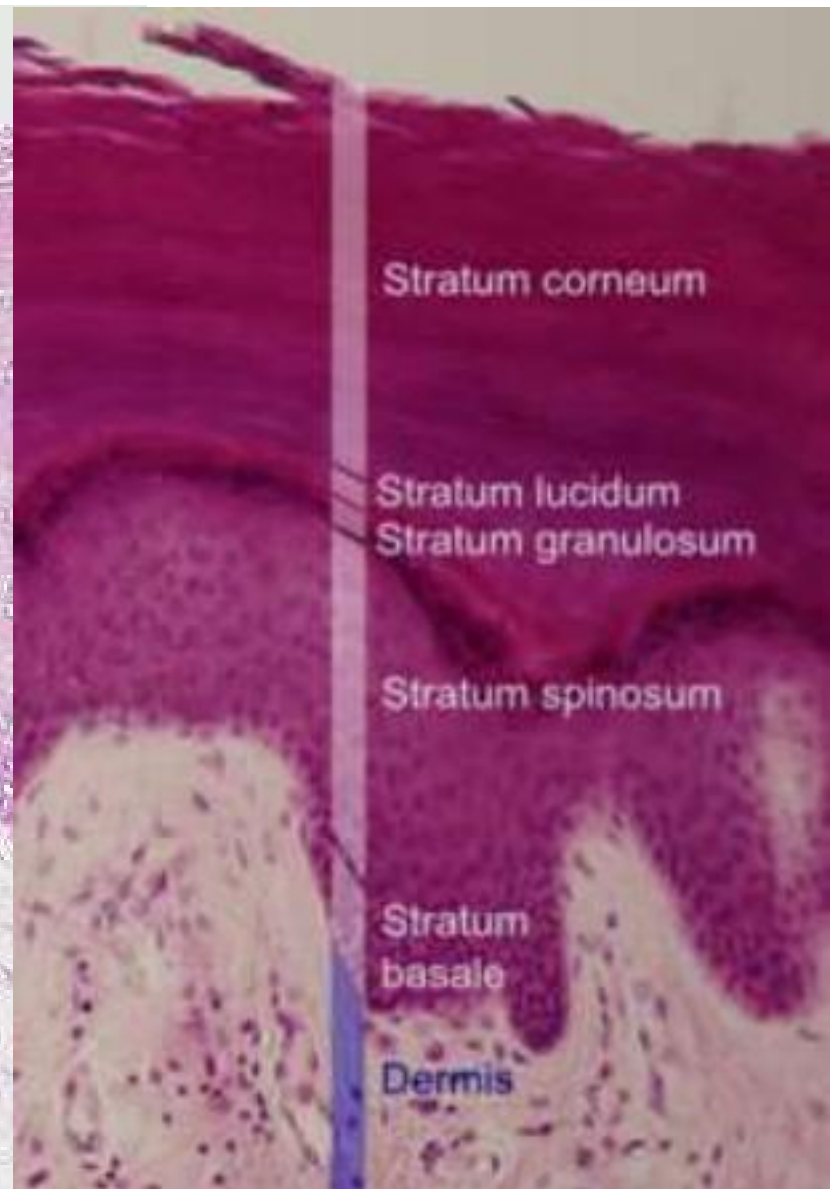

Stratum corneum

Stratum lucidum  
Stratum granulosum

Stratum spinosum

Stratum  
basale

Dermis

# Keratinised Epithelium (Electron Microscopy)

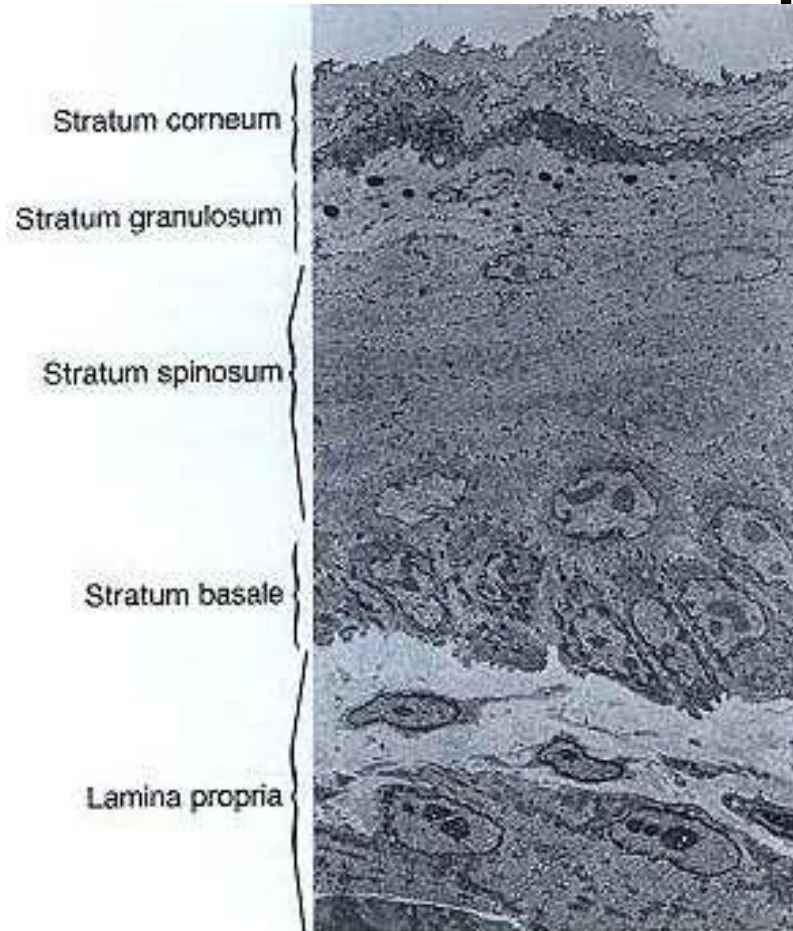

Fig. 14.2 Electron micrograph of keratinized oral mucosa.



# Oral epithelium

- Consists of two populations of cells:
  - Progenitor population
  - Maturing population
- Progenitor cells function is to divide and provide new cells.
- Maturing cells continually undergo a process of differentiation or maturation to form a protective layer





```
graph TD; A[Progenitor Cells] --> B[Stem cells]; A --> C[Amplifying Cells];
```

Progenitor Cells

Stem cells

- Slow dividing
- Maintain basal cell layer

Amplifying Cells

- Rapidly dividing
- Form other cell layers.

# Non – keratinized epithelium

- Nonkeratinized epithelial cells in the superficial layers do not have keratin filaments in the cytoplasm



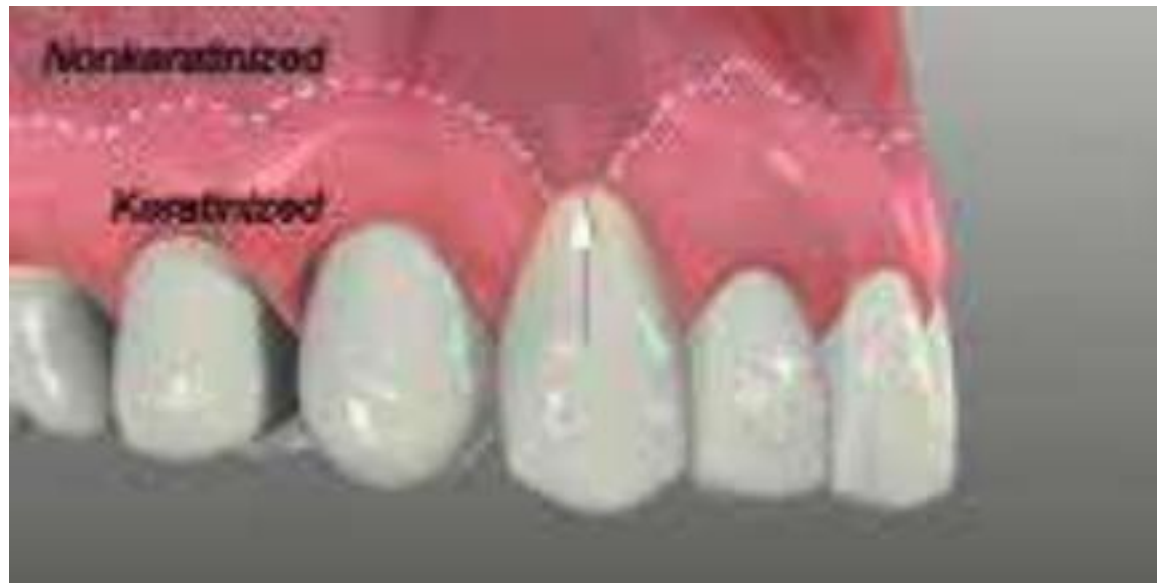

# Difference

## ■ Keratinized

- Layers - basal, spinosum, granular, cornified layer.
- Produce a cornified surface layer.
- Prickly appearance.

## Nonkeratinized

- Layers basal, intermediate, surface layer.
- Do not produce a cornified surface layer.
- Intercellular spaces not obvious-no prickly appearance



# Lamina Propria

## Two Layers

- Papillary layer

Close to epithelial ridges.  
Arranged loosely.

- Reticular layer

Parallel to epithelium.  
Fibers are very thick.

# Cells found in lamina propria

- Fibroblast
- Histiocytes
- Macrophages
- Mast cell
- Polymorph nuclear leucocytes
- Lymphocytes
- Plasma cells
- Endothelial cells

# Submucosa

- It attaches the mucous membrane to the underlying structures – muscle or bone
- loose or a firm attachment and consists of glands, blood vessels, nerves, & adipose tissues.
- connective tissue of various thickness





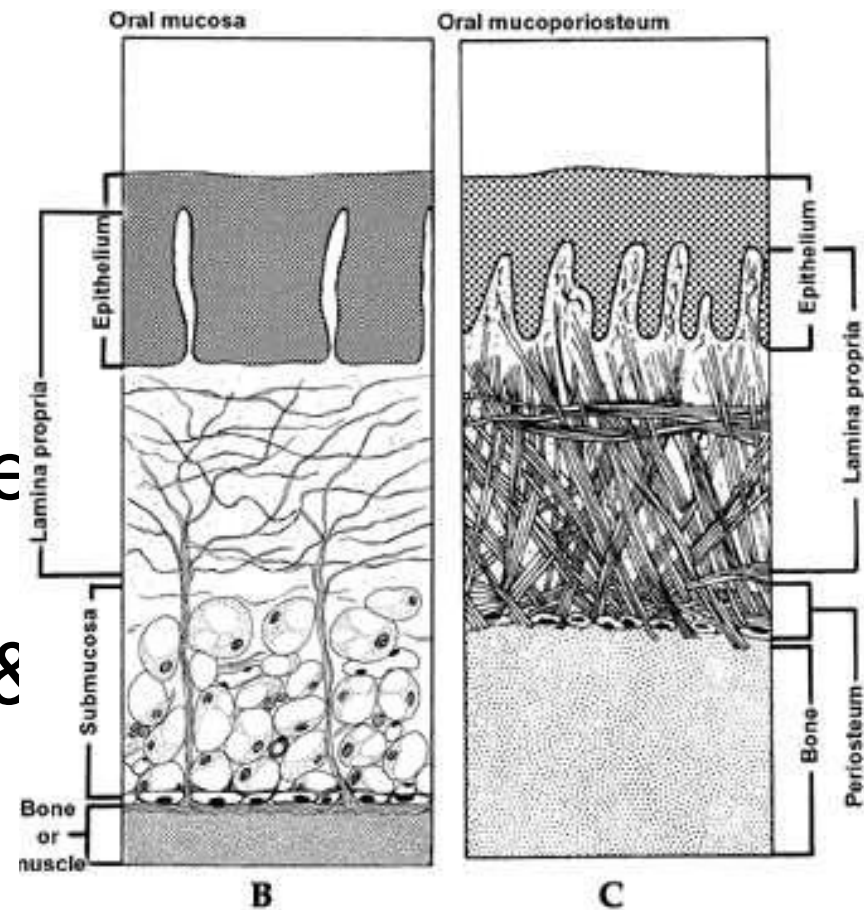

# Lining mucosa


- Covers the floor of mouth, ventral (underside) tongue, alveolar mucosa, cheeks, lips and soft palate.



# Lips, covered by lining mucosa

- Lip has skin on outer surface and labial mucosa on inner surface
- Between these tissues lie vermillion/red/transition zone
- Lips have striated muscle that are part of muscles of facial expression
- Minor mucous salivary glands in submucosa beneath oral mucosa
- Skin on outer surface is similar to skin elsewhere with a keratinised layer of epithelium on a bed of connective tissue





Vermilion zone, Junction between the skin and mucous membrane of the lip

- Lacks appendages of skin
- Occasional sebaceous glands at corner of mouth
- Requires constant moistening to prevent drying
- Epithelium: keratinised but thin and translucent
- CT papillae of lamina propria long, narrow; has capillary loops. Hence the red colour



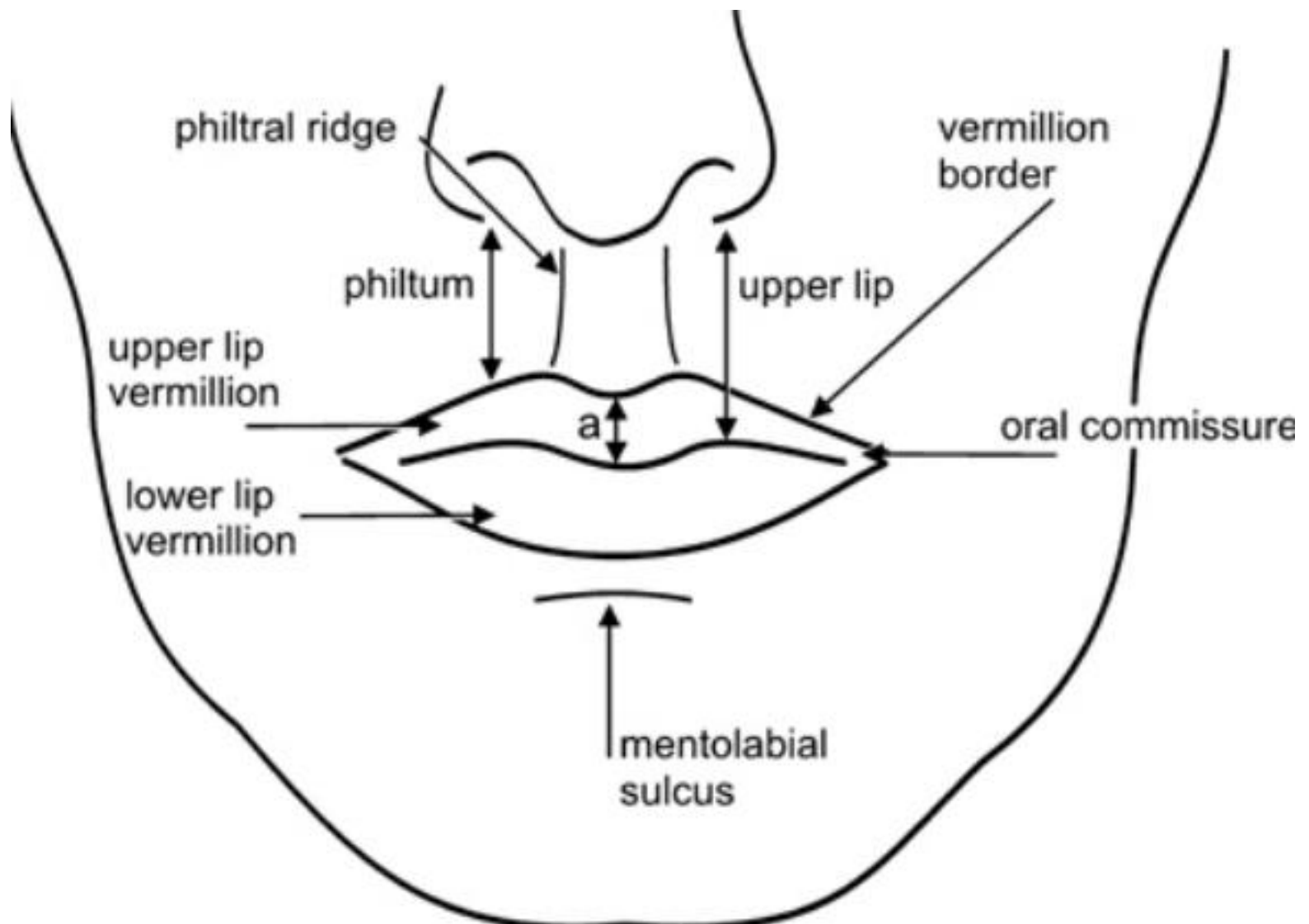

# Labial mucosa and cheek

- Inner surface of lip
- Covered by relatively thick non keratinised epithelium
- Wide lamina propria
- Short irregular papillae
- Submucosa with minor salivary glands    Dense CT strands bind mucosa to underlying orbicularis oris
- Sebaceous glands may be present in cheek as Fordyce spots

# Labial mucosa




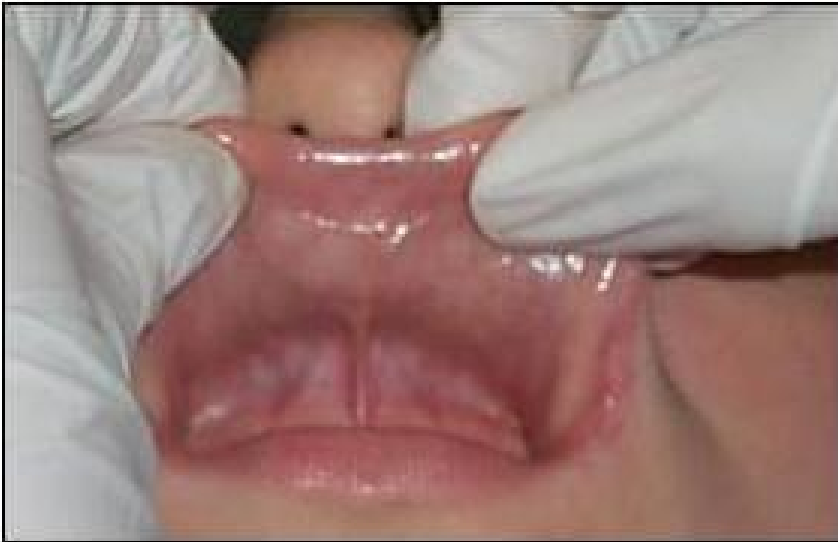

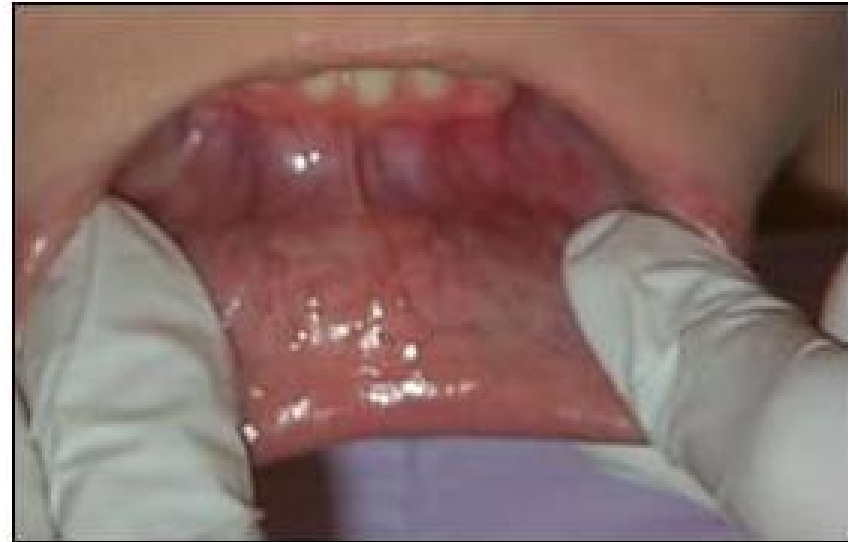

# cheek





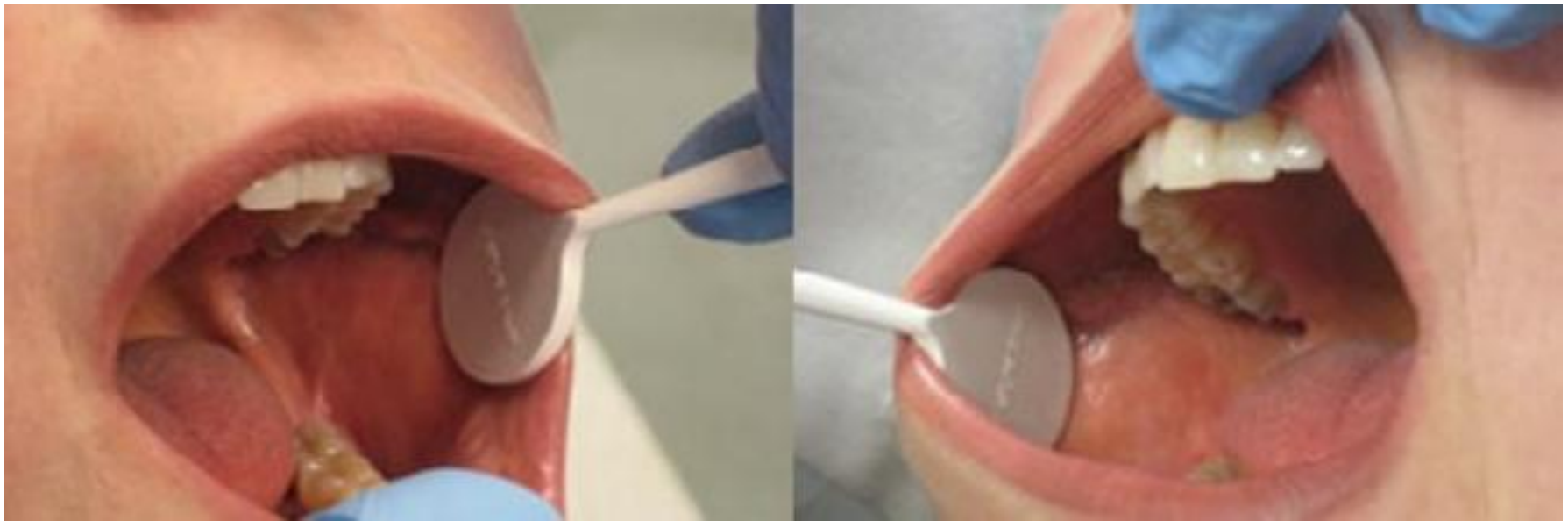

# Masticatory mucosa

- Covers areas like **hard palate and gingiva** which are exposed to compressive and shear forces and to abrasion during mastication of food.
- Epithelium: moderately thick, frequently orthokeratinised though areas of parakeratinisation may be seen

- 
- Junction between epithelium and lamina propria: convoluted with numerous elongated papillae
  - Lamina propria: thick, contains dense network of collagen fibres as large closely packed bundles enabling mucosa to resist heavy loading.

# **Mucosa of the Tongue – Specialised mucosa**

- Anatomical division
- It is divided into two parts by a V-shaped groove known as sulcus terminalis.
- Anterior 2/3rd or papillary portion or body of the tongue contains lingual papillae.
- Posterior 1/3rd is lymphatic portion or base of the tongue contains lingual tonsil.



# The different papillae found on the dorsal surface of the tongue are:

- Filiform papillae
- Fungiform papillae
- Circumvallate papillae
- Foliate papillae



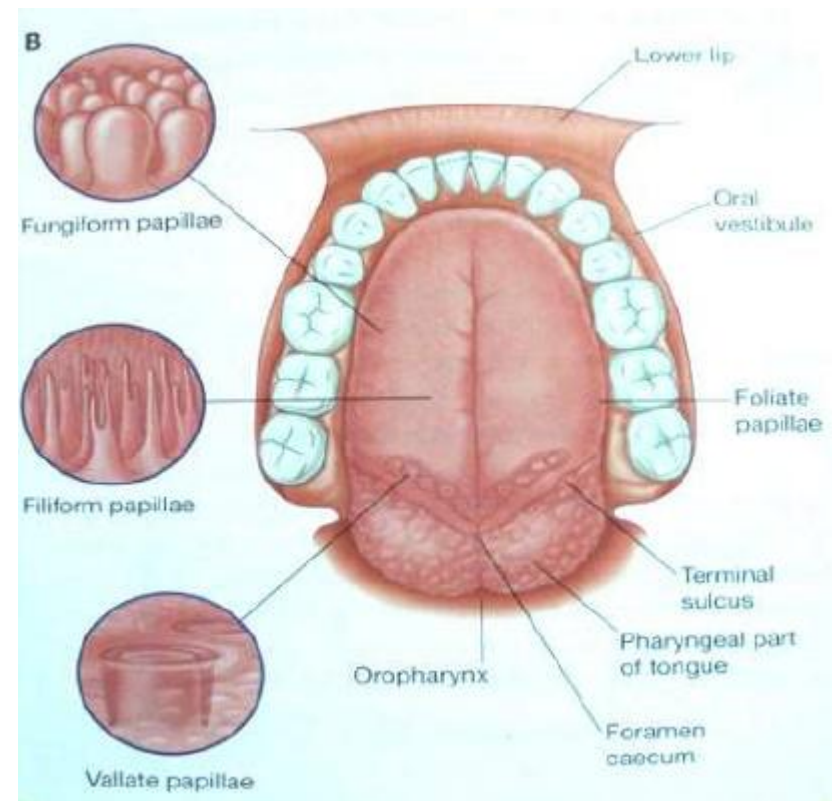

# Filliform papillae

- Pointed extensions of the keratinized epithelial cells
- Most numerous papillae of the tongue
- Not associated with taste buds



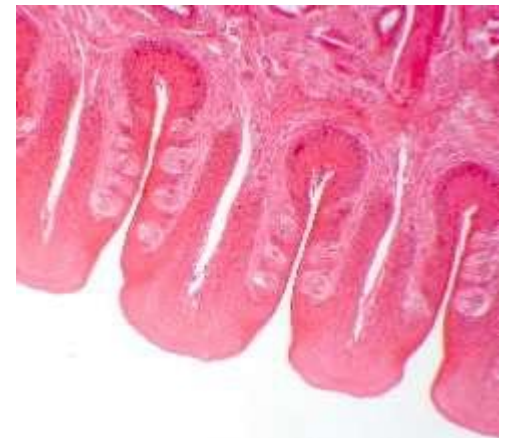

# Fungiform papillae

- Fewer than the filiform papillae and are scattered over the dorsal surface of the tongue
- Rounded elevations above the surface of the tongue
- Have taste buds on their superior surfaces
- Not keratinized

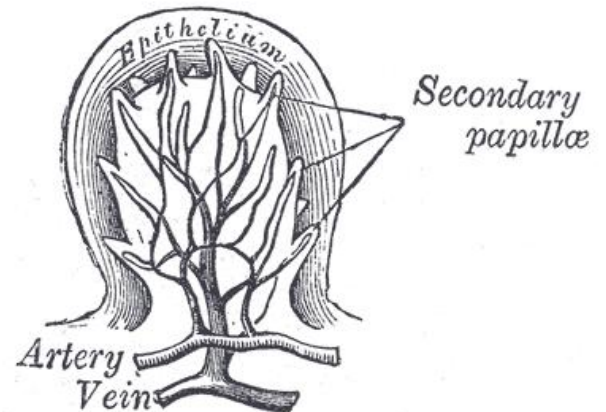

# Circumvallate papillae

- Located at the junction of the anterior two thirds (body) and posterior one thirds (base) of the tongue
- There are eight to twelve in number
- Lined with taste buds and also openings of serous glands
- The secretion from the serous glands washes away food for renewal of taste

# Circumvallate papillae





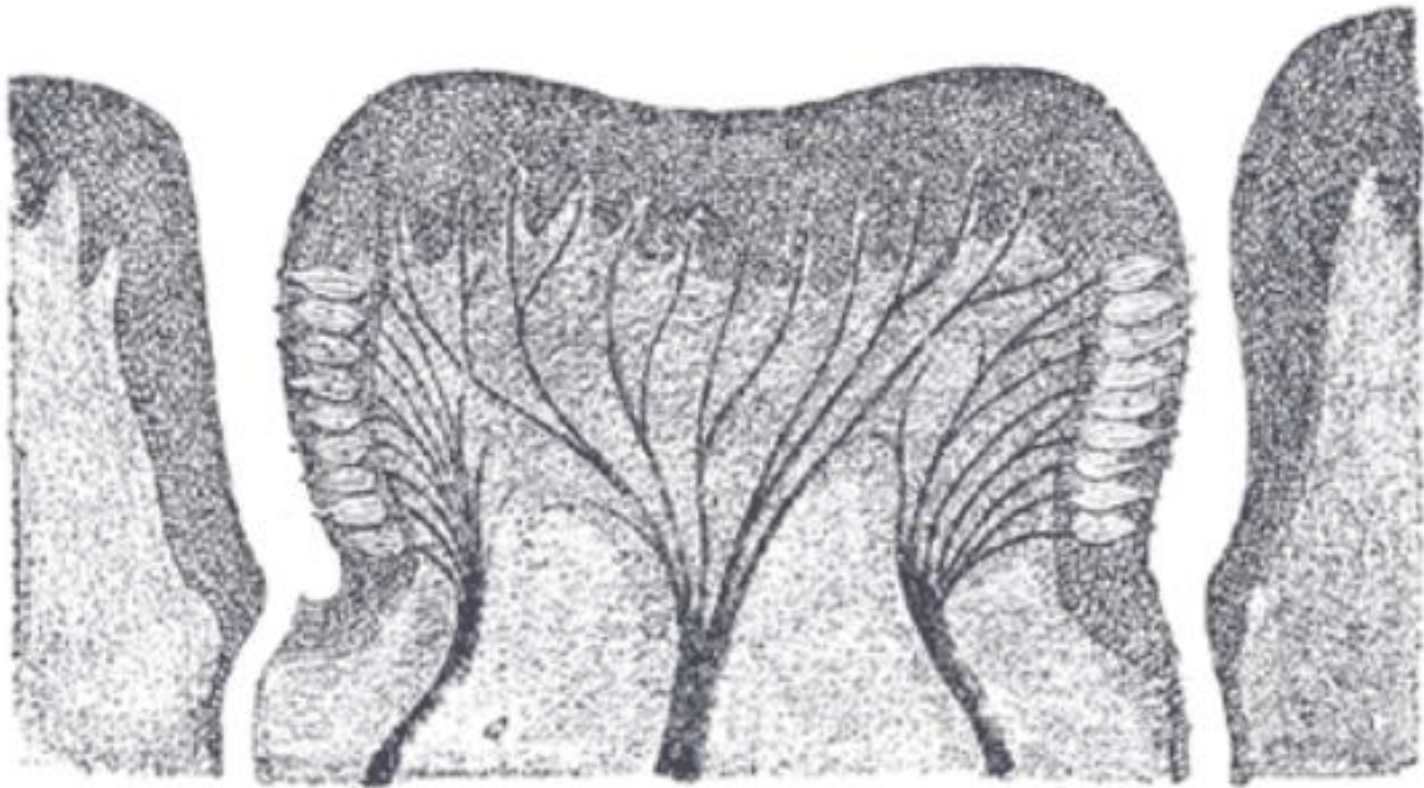

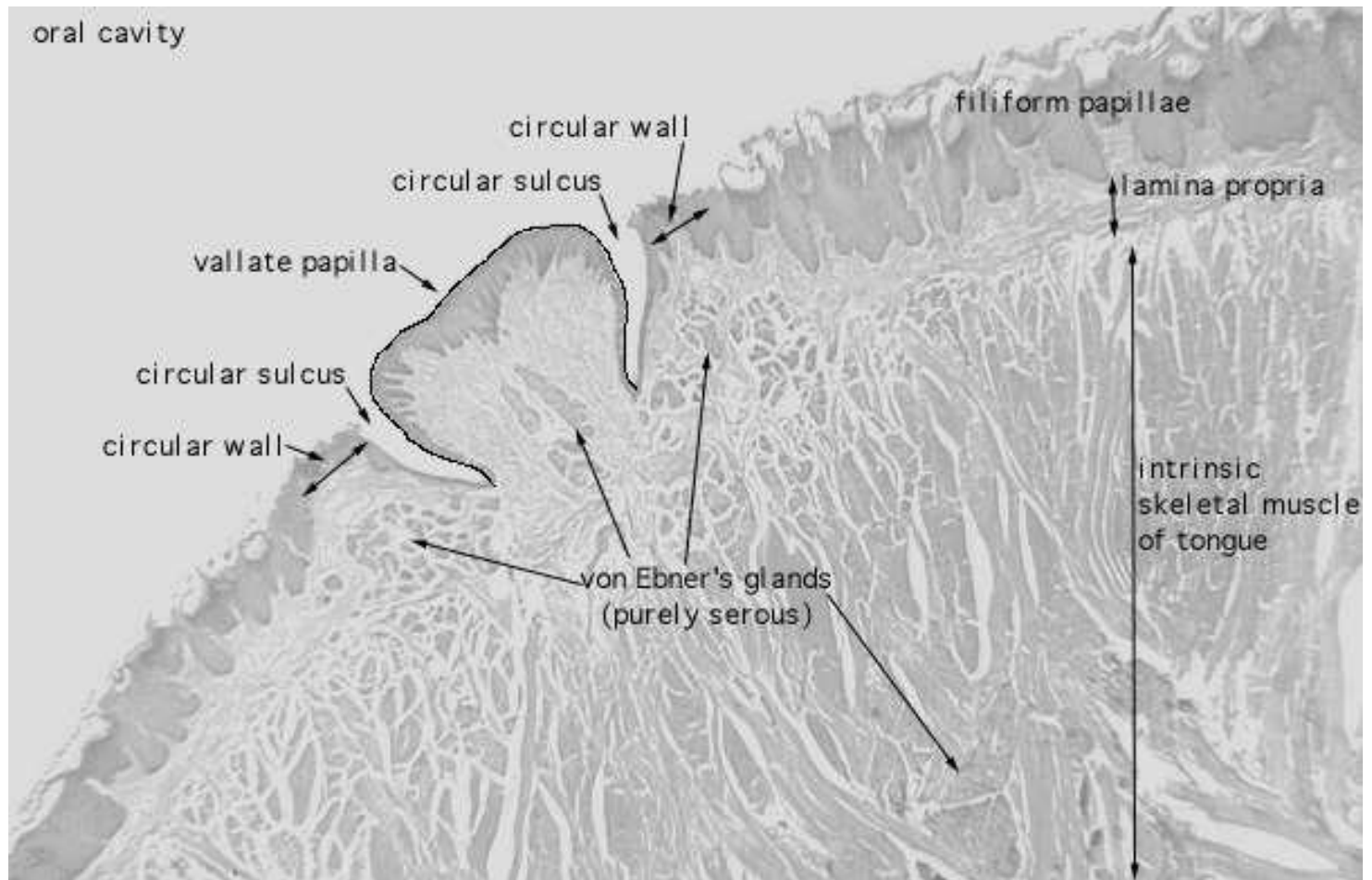

# Foliate papillae

- Located in the furrows along the posterior sides of the tongue
- Lined with taste buds
- Not prominent in human beings



# Foliate papillae



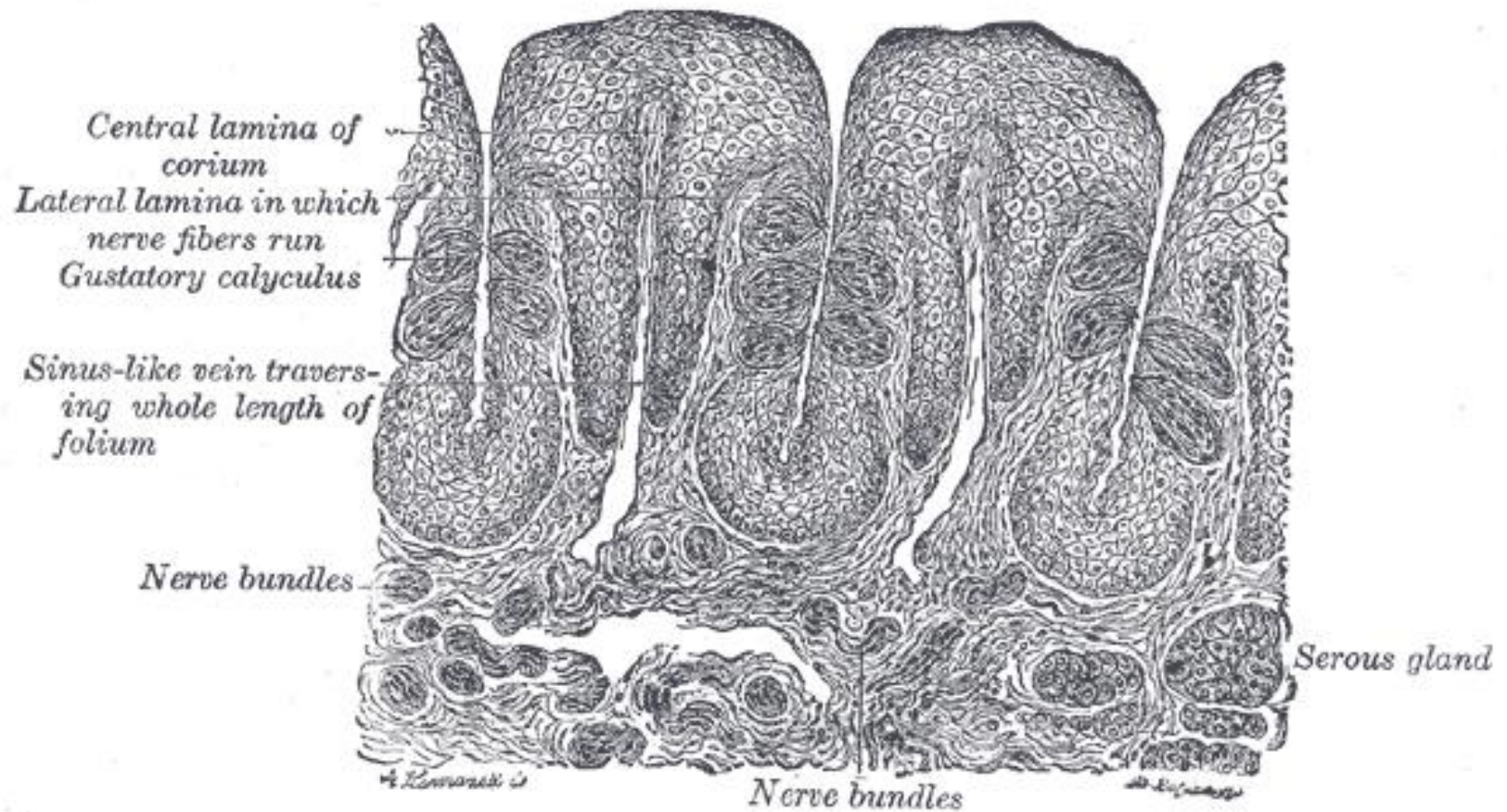

# Taste bud

Shier, David (2016). *Hole's Human Anatomy and Physiology*.

- **Taste buds** contain the taste receptor cells, which are also known as gustatory cells. The taste receptors are located around the small structures known as papillae found on the upper surface of the tongue, soft palate, upper esophagus, the cheek, and epiglottis.

Taste buds are small structures present within the papillae of the tongue

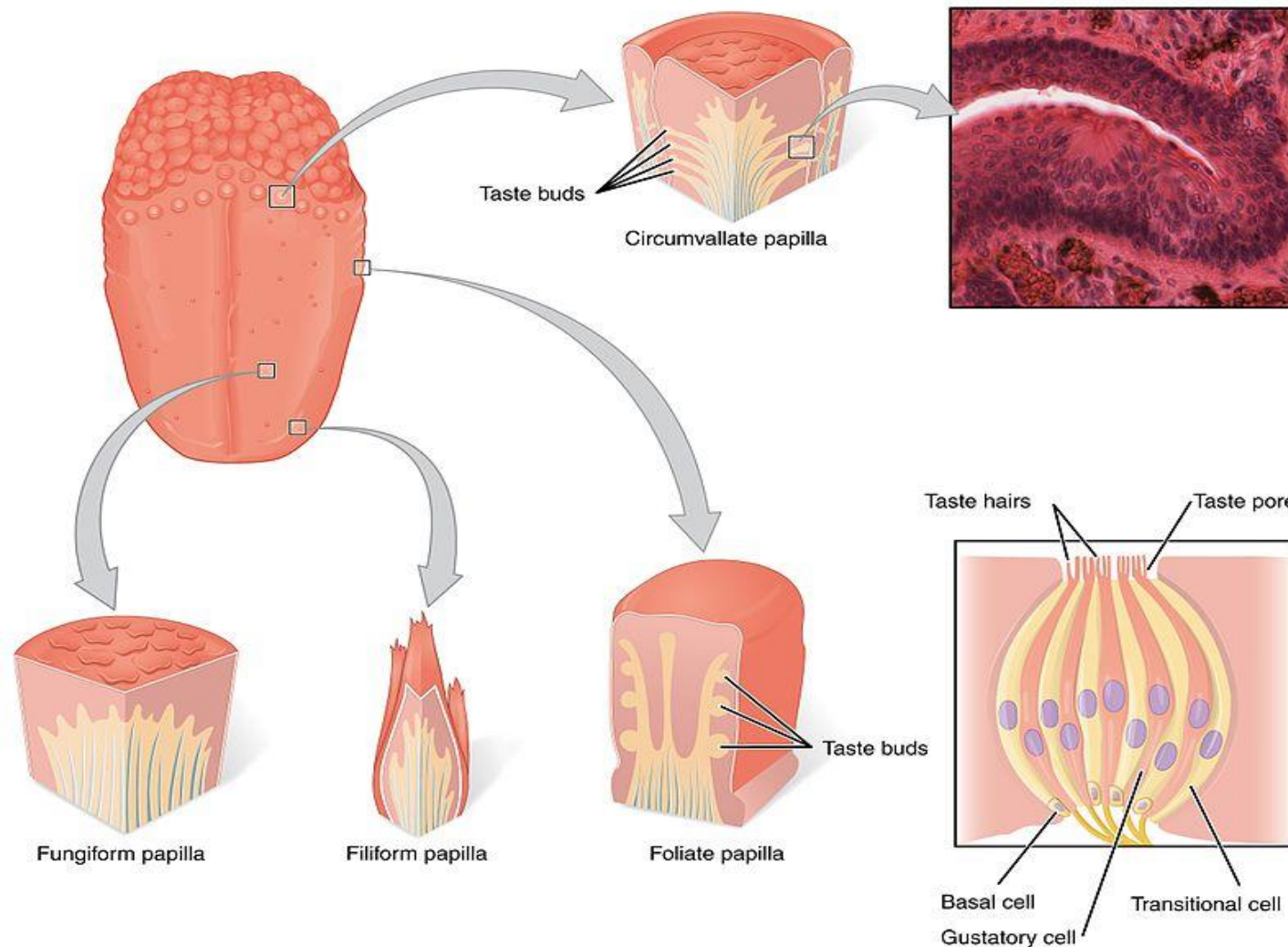

# Function

Susan Standring (editor in chief)] (2008). "Chapter 33: NECK AND UPPER AERODIGESTIVE TRACT". *Gray's anatomy : the anatomical basis of clinical practice*

- Lingual papillae, particularly filiform papillae, are thought to increase the surface area of the tongue and to increase the area of contact and friction between the tongue and food. This may increase the tongue's ability to manipulate a bolus of food, and also to position food between the teeth during mastication (chewing) and swallowing.

# Lingual papillae localization





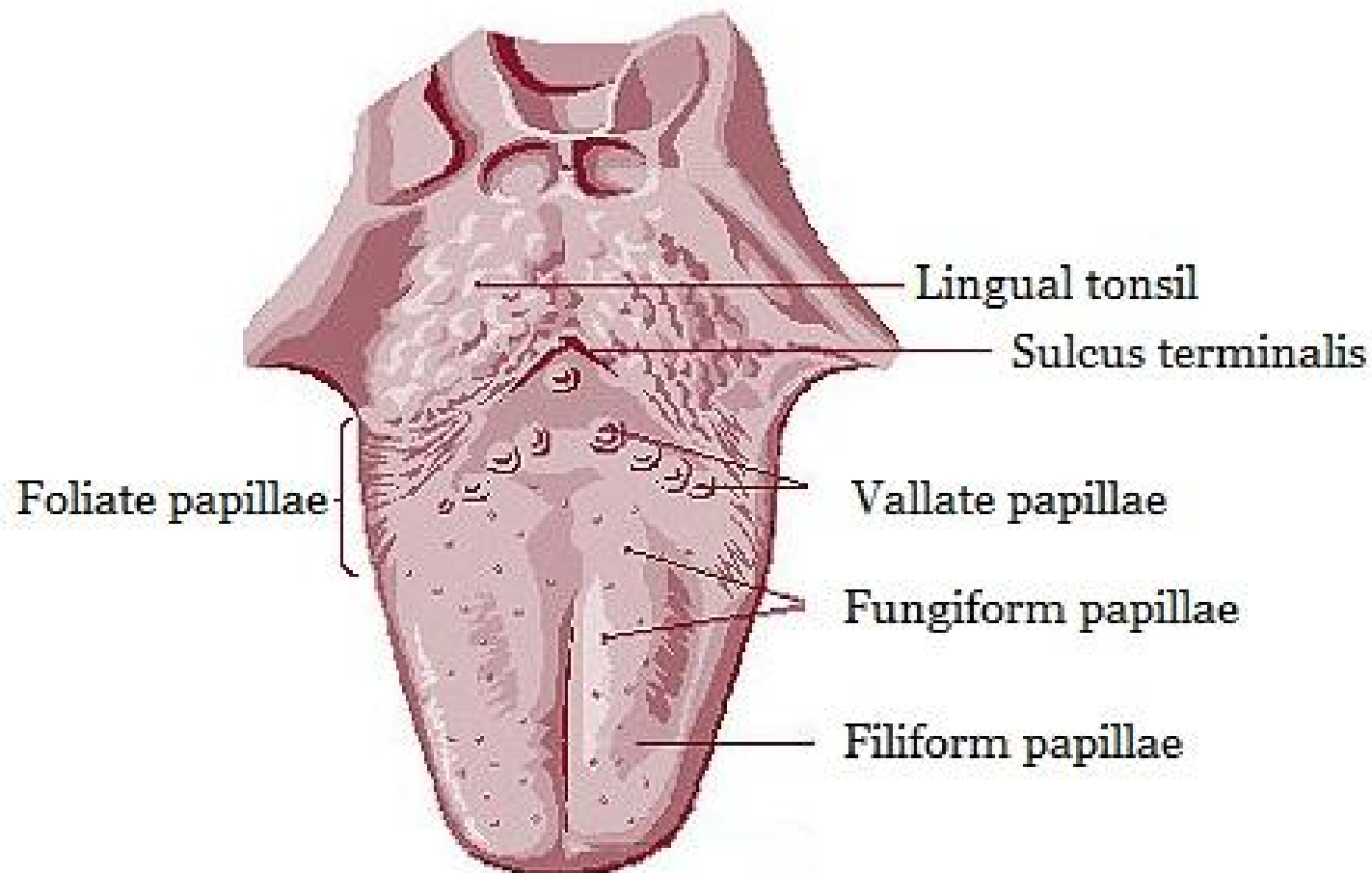

# Hard Palate

- Covered by masticatory mucosa lateral regions of the posterior part contains palatine glands

# Gingiva

- Covers the alveolar process of jaws and surrounds the cervical portion of teeth.
- It develops from the union of oral epithelium and reduced enamel epithelium

- Gingiva can be classified as
- Free gingiva,
- Attached gingiva and
- Interdental papilla










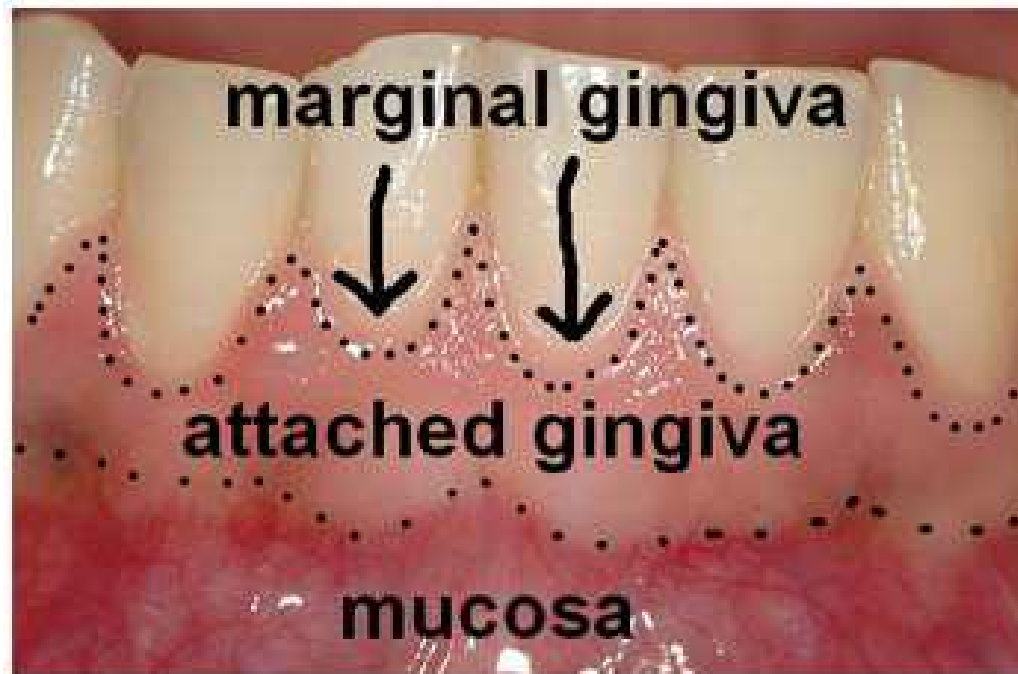

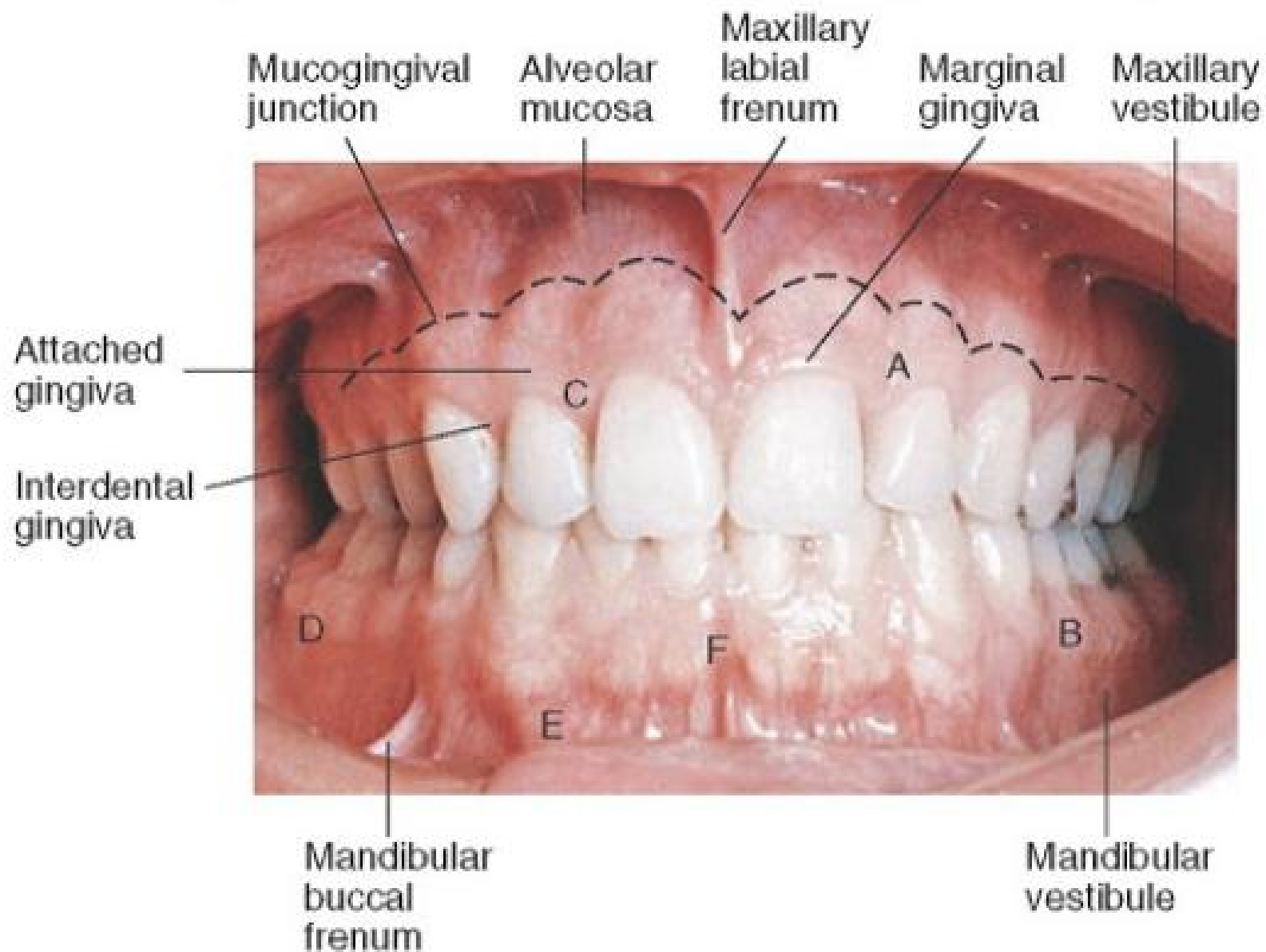

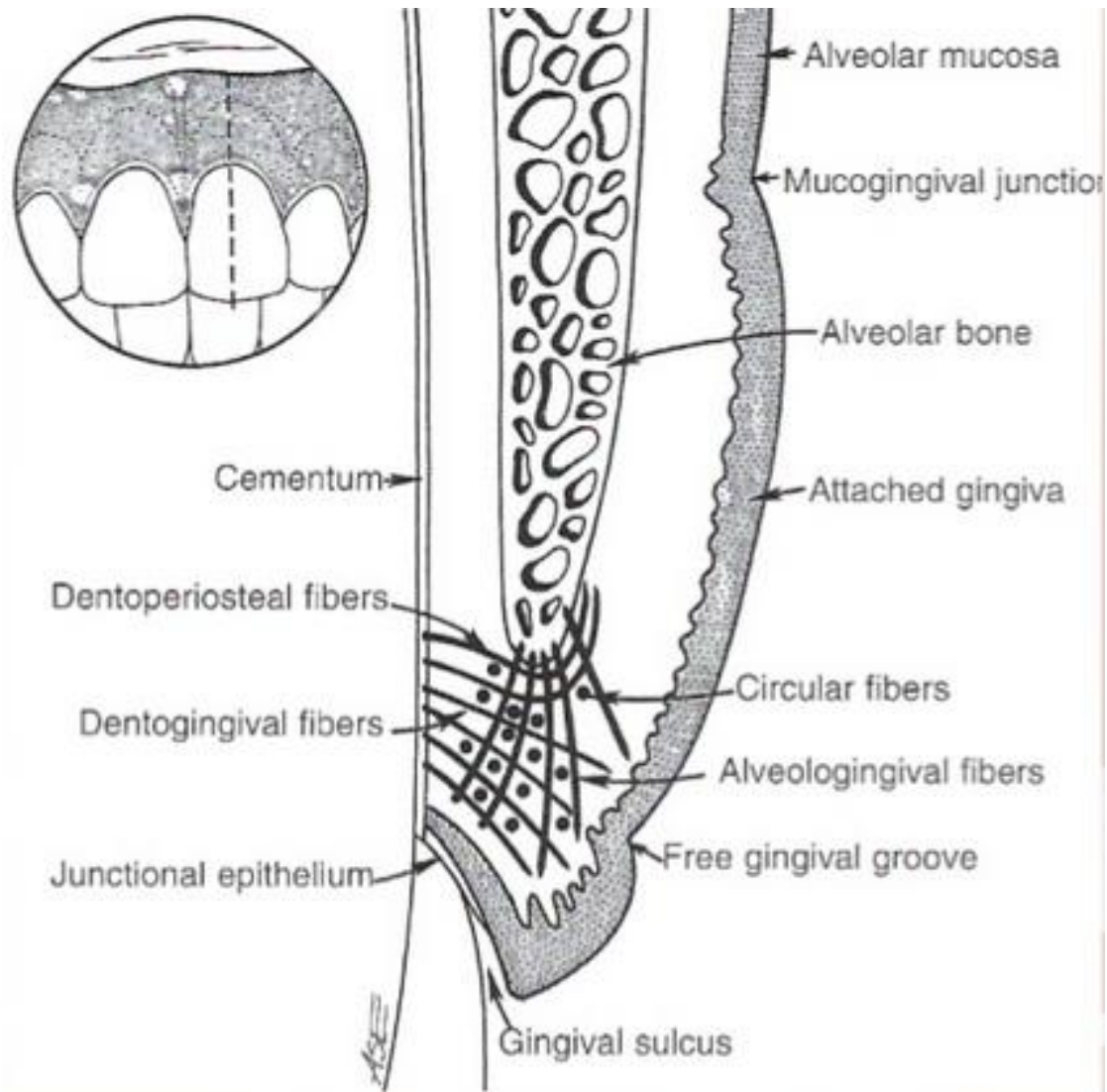

Histology of gingiva



## Oral Manifestations of Systemic Diseases at eMedicine

- The oral cavity has sometimes been described as a **mirror** that reflects the health of the individual.



Mak, Karen (2009). "Scarless healing of oral mucosa is characterized by faster resolution of inflammation and control of myofibroblast action compared to skin wounds in the red Duroc pig model". *Journal of Dermatological Science*.

- The oral mucosa tends to heal faster and with less scar formation compared to the skin.



# oral lesions

## PRIMARY LESION:

- Macule, Plaques, Papule, Patch
- Nodule, Tumor
- Vesicle, Bulla, Pustule
- Petechia, Ecchymosis



# SECONDARY LESION

- Erosion,
- Ulcer,
- Scar,
- Infiltration.

**Macule:** Sharply circumscribed discoloration (flat) up to 1 cm in diameter



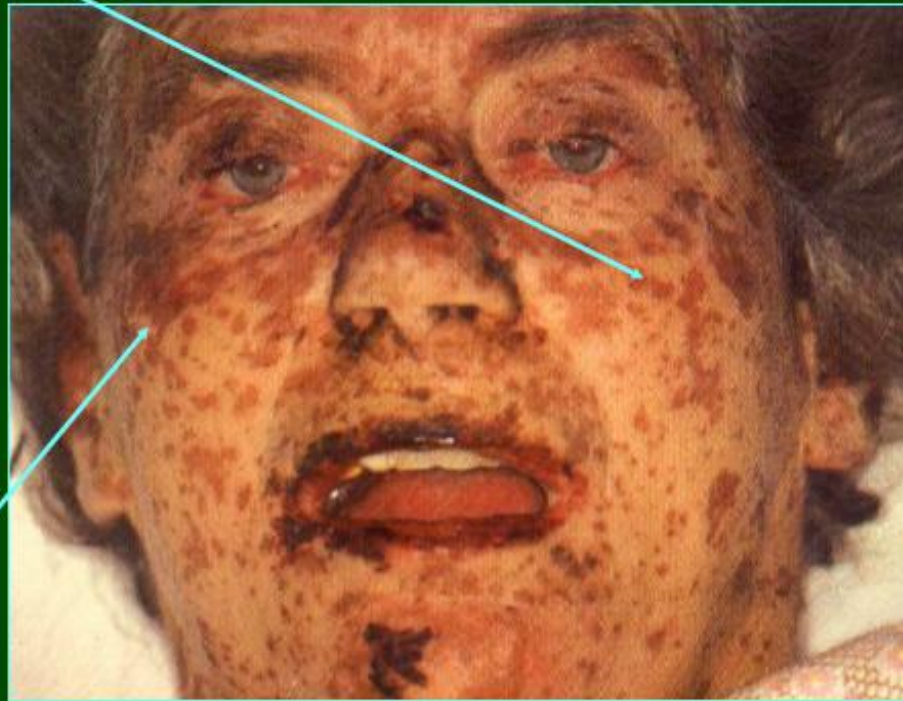

**Patch:** Sharply circumscribed discoloration (flat) more than 1 cm in diameter

**Papule:** Well circumscribed, solid, flat-topped raised lesion up to 1 cm in diameter



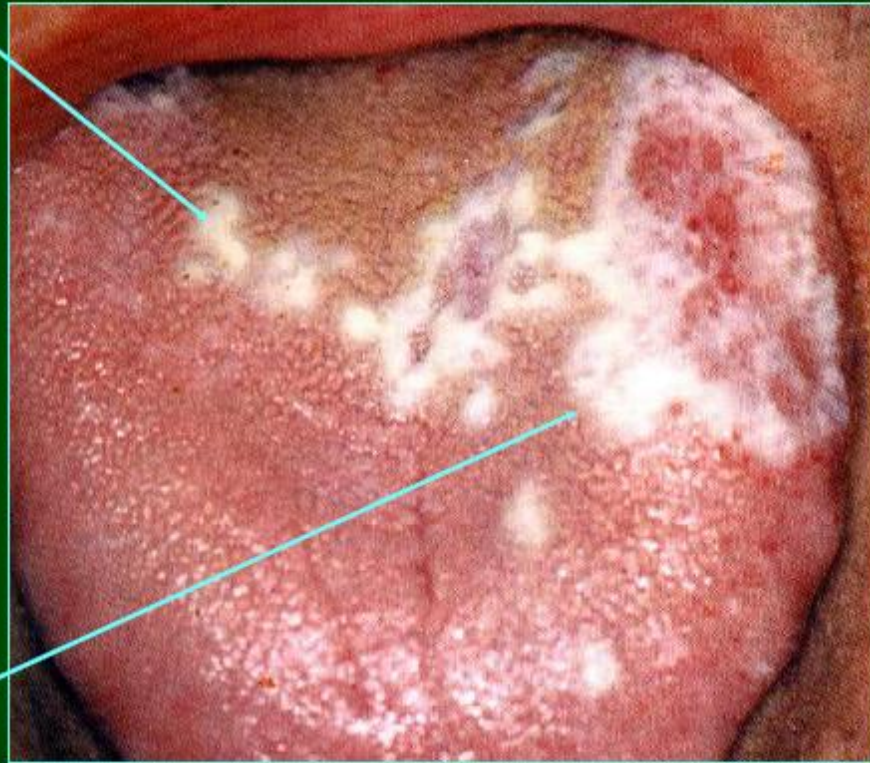

**Plaque:** Well circumscribed solid raised lesion more than 1 cm in diameter



**Nodule:** Well circumscribed solid, rounded projection up to 1 cm in diameter



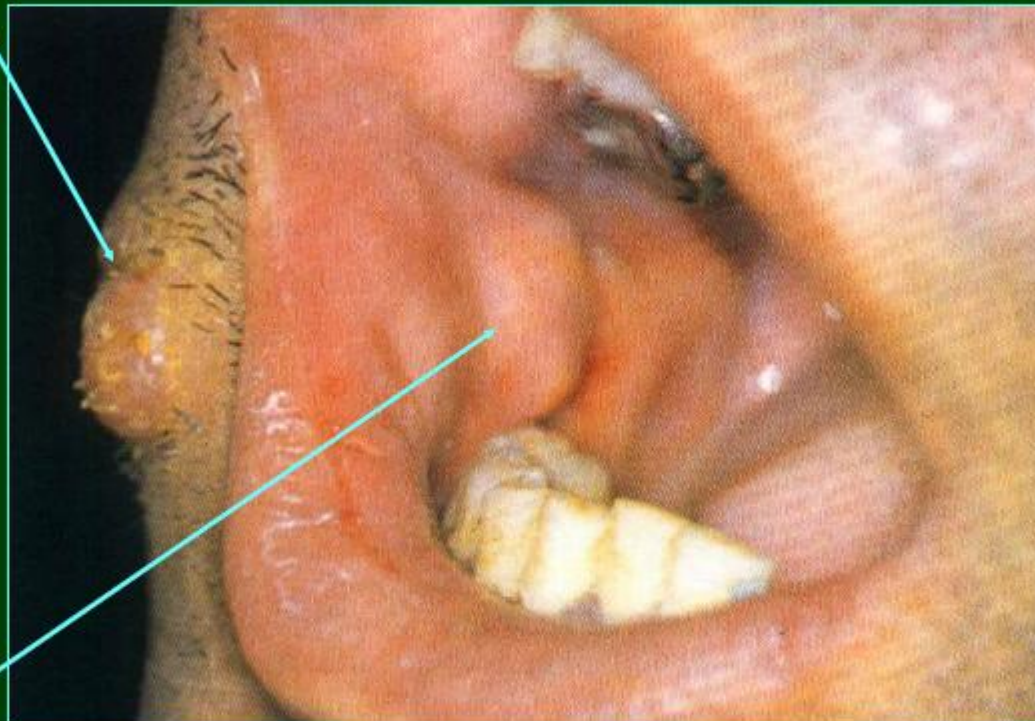

**Tumor:** Well circumscribed solid, rounded projection more than 1 cm in diameter



**Vesicle:** Sharply circumscribed serous fluid-filled elevation up to 1 cm in diameter



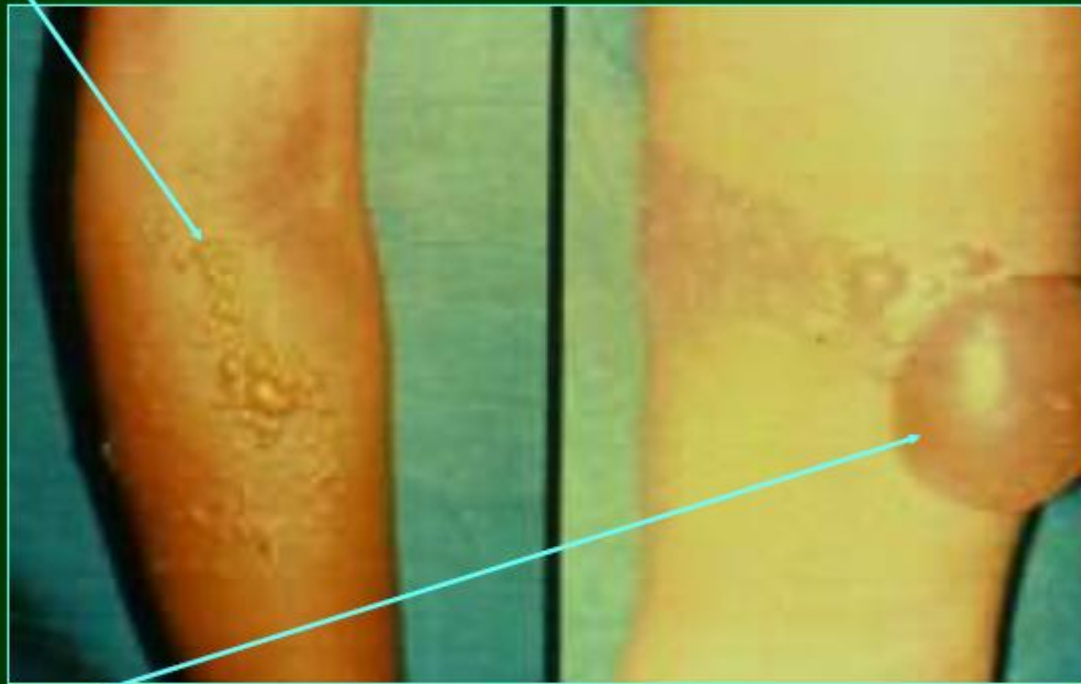

**Bulla:** Sharply circumscribed serous fluid-filled elevation more than 1 cm in diameter

**Vesicle:** Sharply circumscribed serous fluid-filled elevation up to 1 cm in diameter



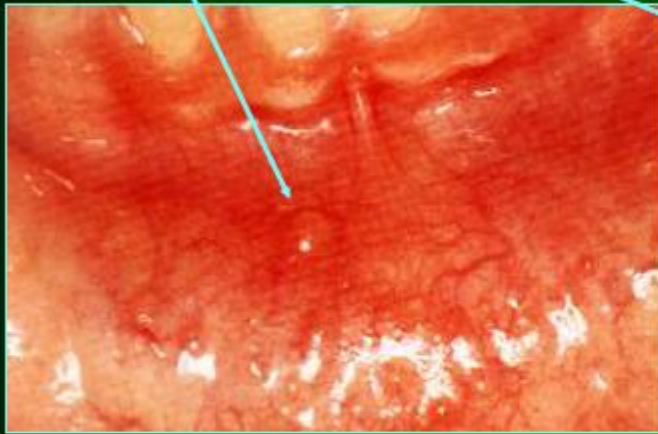

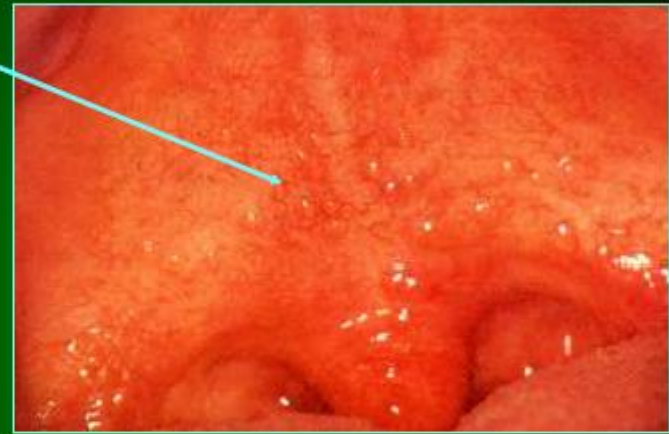

**Bulla:** Sharply circumscribed serous fluid-filled elevation more than 1 cm in diameter

**Vesicle:** Sharply circumscribed serous fluid-filled elevation up to 1 cm in diameter



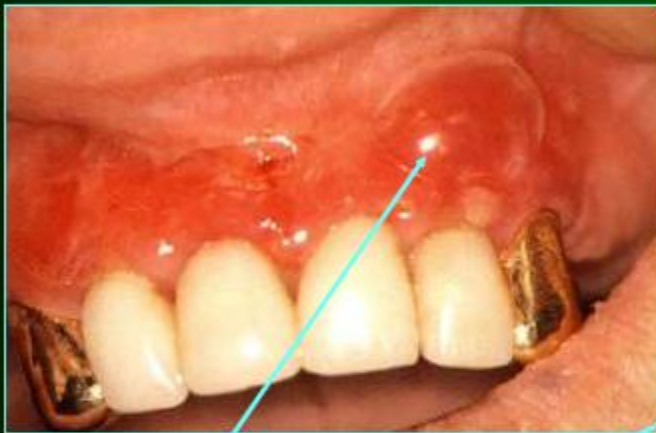

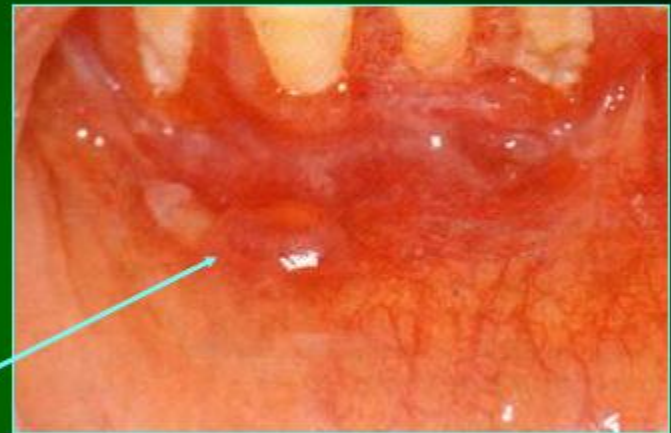

**Bulla:** Sharply circumscribed serous fluid-filled elevation more than 1 cm in diameter

**Pustule:** Sharply circumscribed pus-filled elevation similar to vesicle or bulla



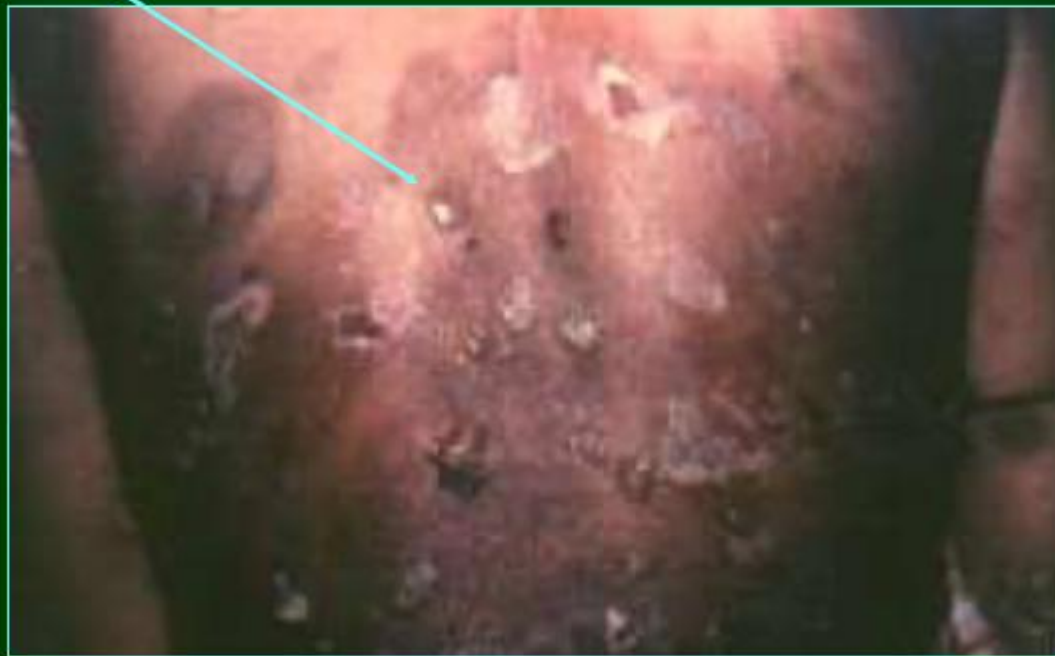

**Petechiae:** Sharply circumscribed deposit of blood or blood pigments up to 1 cm in diameter



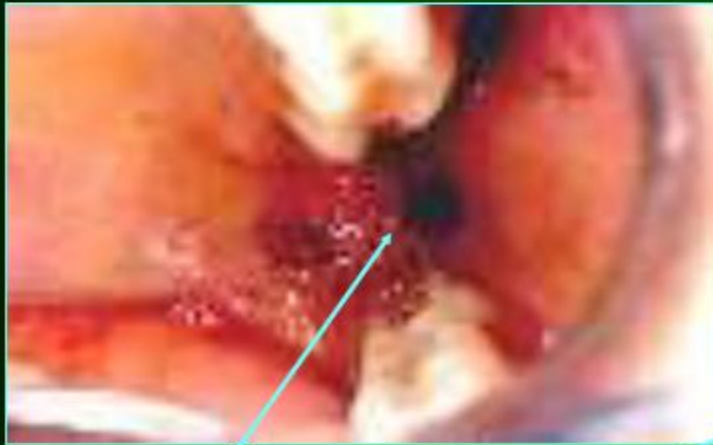

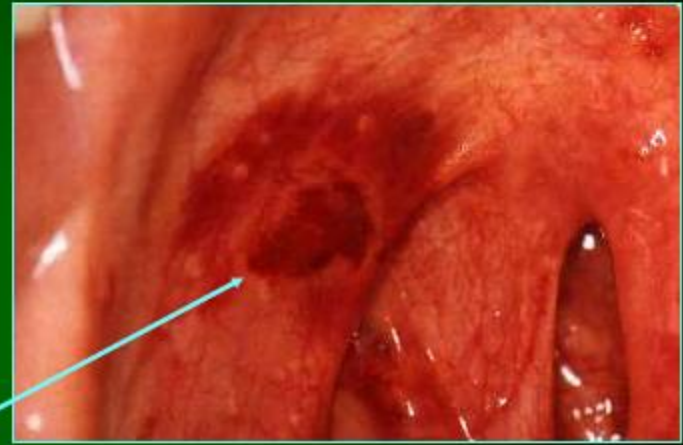

**Ecchymosis:** Sharply circumscribed deposit of blood or blood pigments more than 1 cm in diameter

**Erosion:** Loss of superficial layers of epithelium



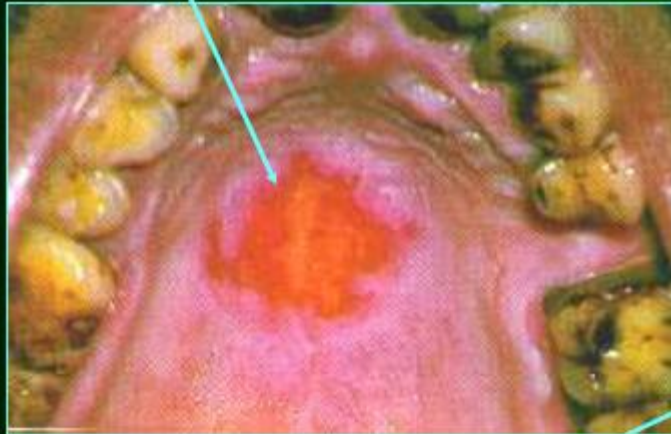

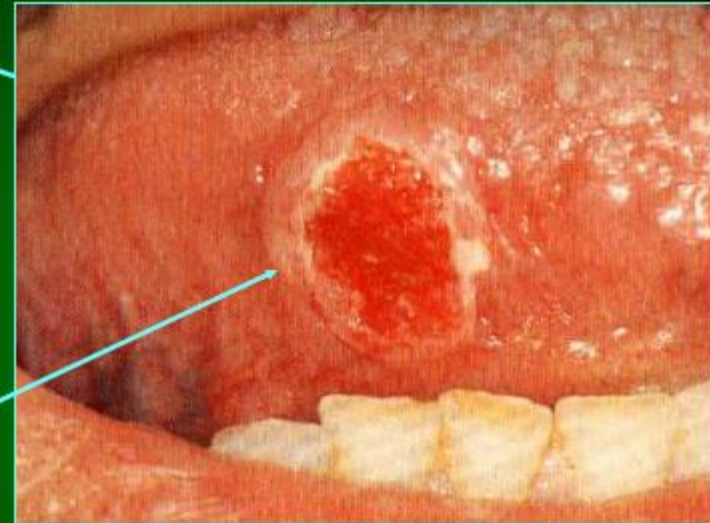

**Ulcer:** Break in the continuity of the epithelium (deeper than an erosion)

**Scar:** Deposit of highly fibrous tissue subsequent to ulcer or injury




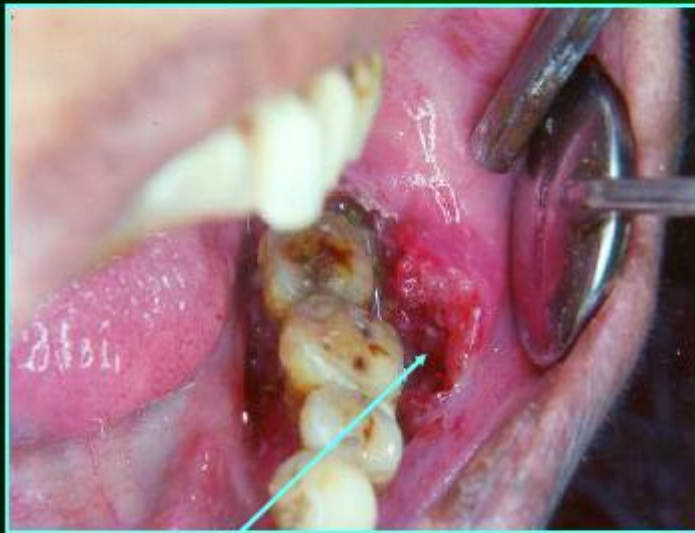

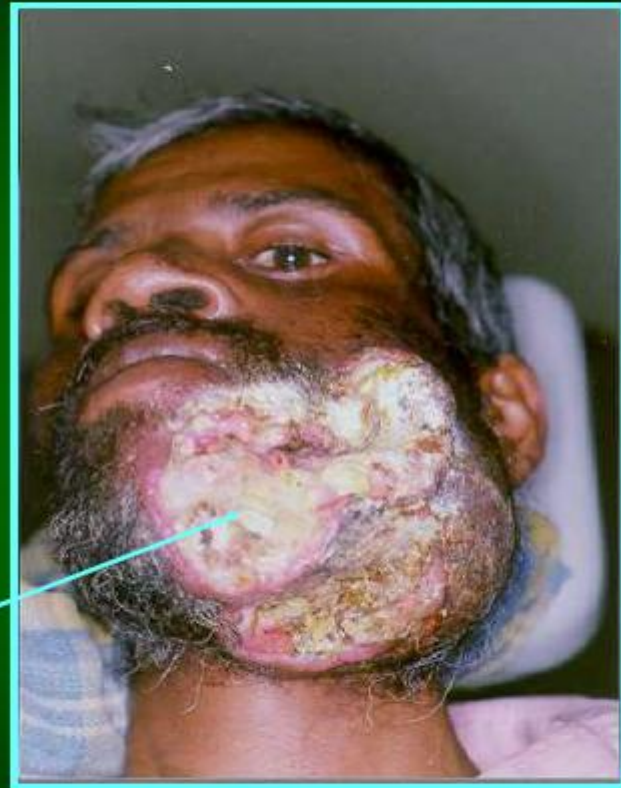

**Infiltration:** Extension of the primary lesion into the deeper tissue causing fixity or induration



# Oral Examination

- **Many diseases (systemic or local) have signs that appear on the face, head & neck or intra-orally.**
- **Making a complete examination can help you create a differential diagnosis in cases of abnormalities and make treatment recommendations based on accurate assessment of the signs & symptoms of disease.**



- 
- **Each disease process may have individual manifestations in an individual patient**
  - **And there may be individual host reaction to the disease**
  - **Careful assessment will guide the clinician to accurate diagnosis**

# Equipment

- Assure that you have all the supplies
- necessary to complete an oral examination
- Mirror
- Tissue retractor (tongue blade)
- Dry gauze



# Equipment

- You must dry some of the tissues in order to observe the nuances of any color changes



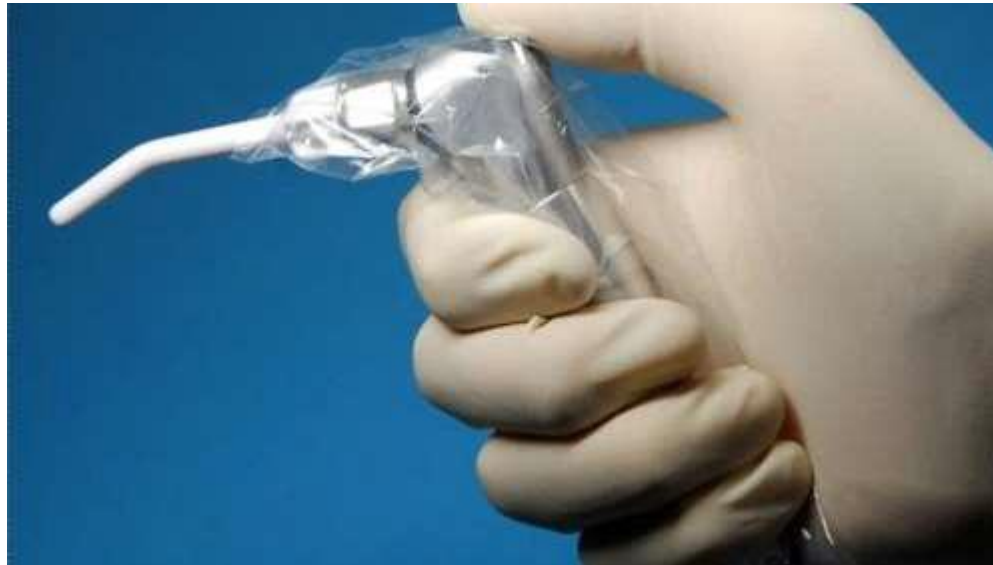

# Breath

- Oral odors can indicate:
- Infection: caries, periodontal dx
- URT infections
- Chronic G.I. disturbances
- Lung abscess
- Diabetic acidosis
- Uremia, kidney problem
- Liver failure: mousy, musty odor
- Self-medication with alcohol



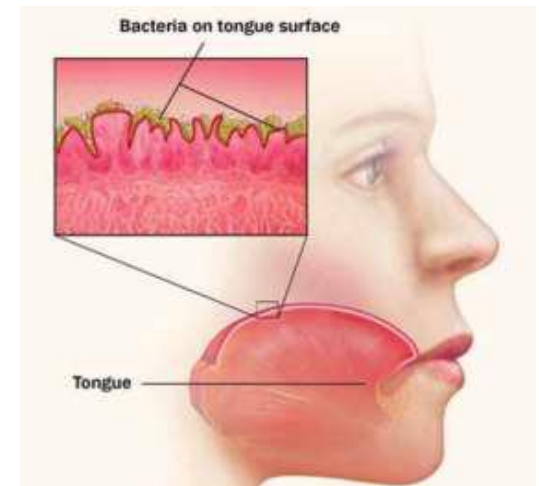

# Extra-oral examination

- Observe: color of skin, eyes



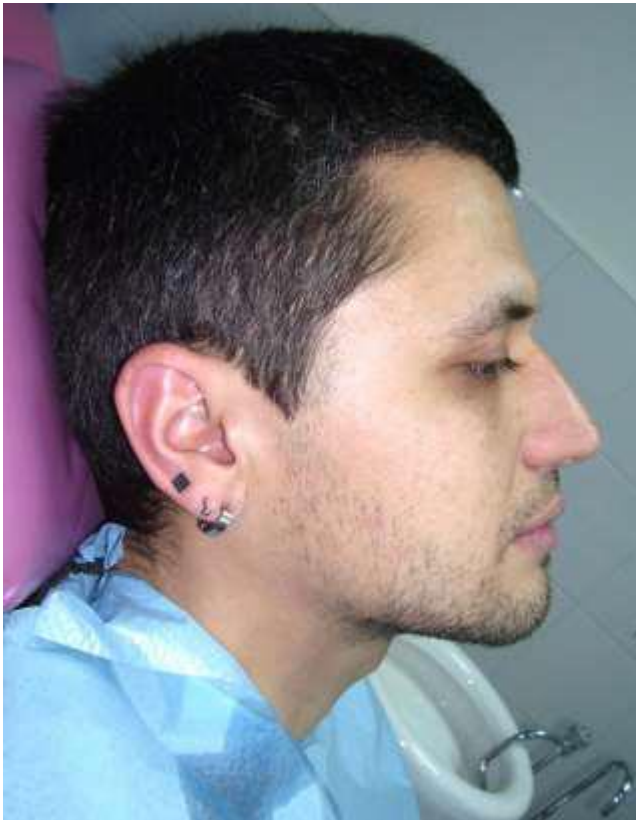

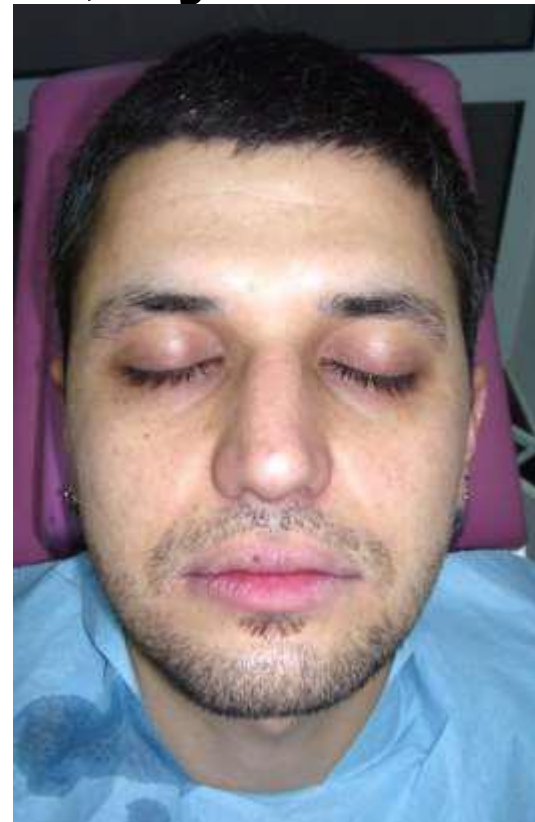

# Extra-oral examination

- Major salivary glands (palpation)
- -Position
- -Size



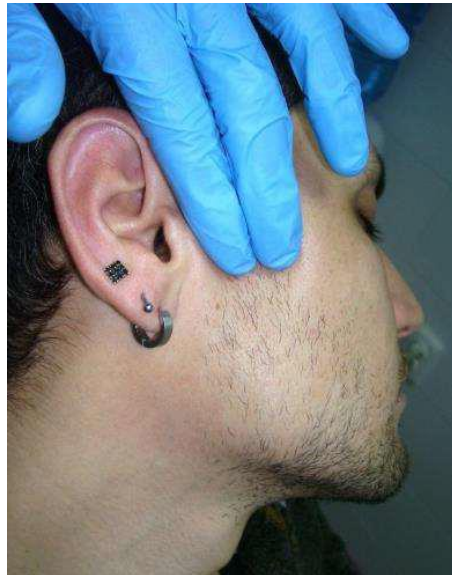

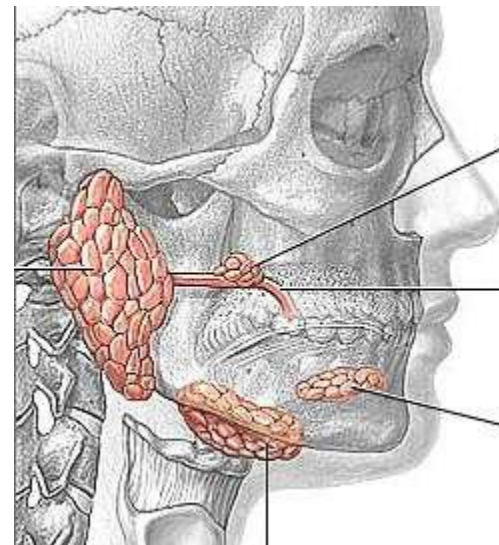

# Extra-oral examination

- TMJ
- Palpate upon opening
- Use stethoscope to listen to sounds





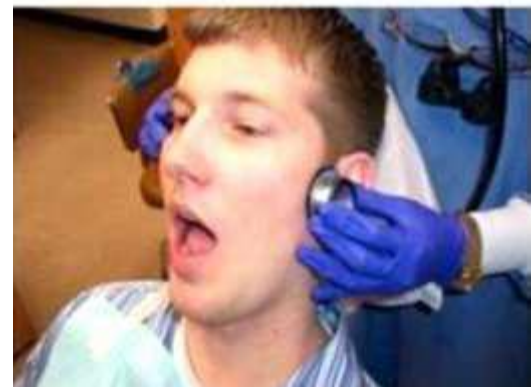

# Extra-oral examination

- **Digestion mussels –  
m. masseter m.  
temporalis**
- Bidigital palpation  
during function
- Pain?
- Trismus (lockjaw)
- Tumors?





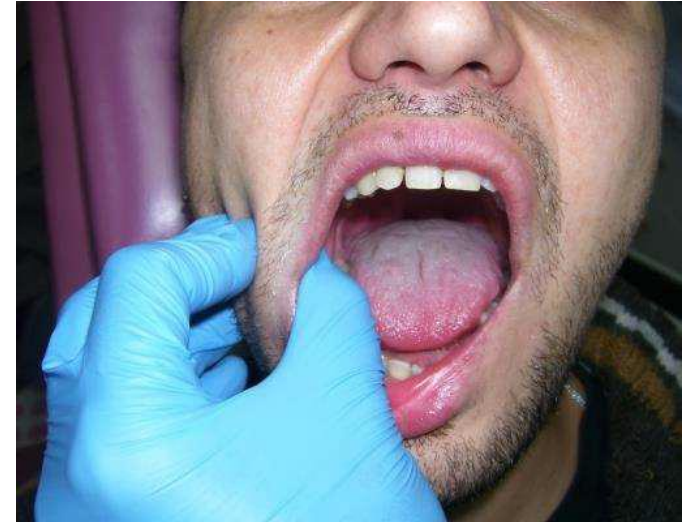

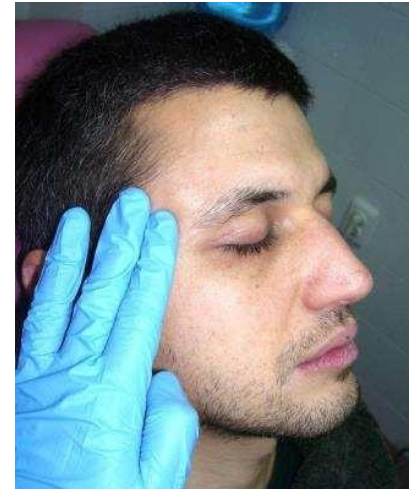

# Extra-oral examination

- Lymph node palpation



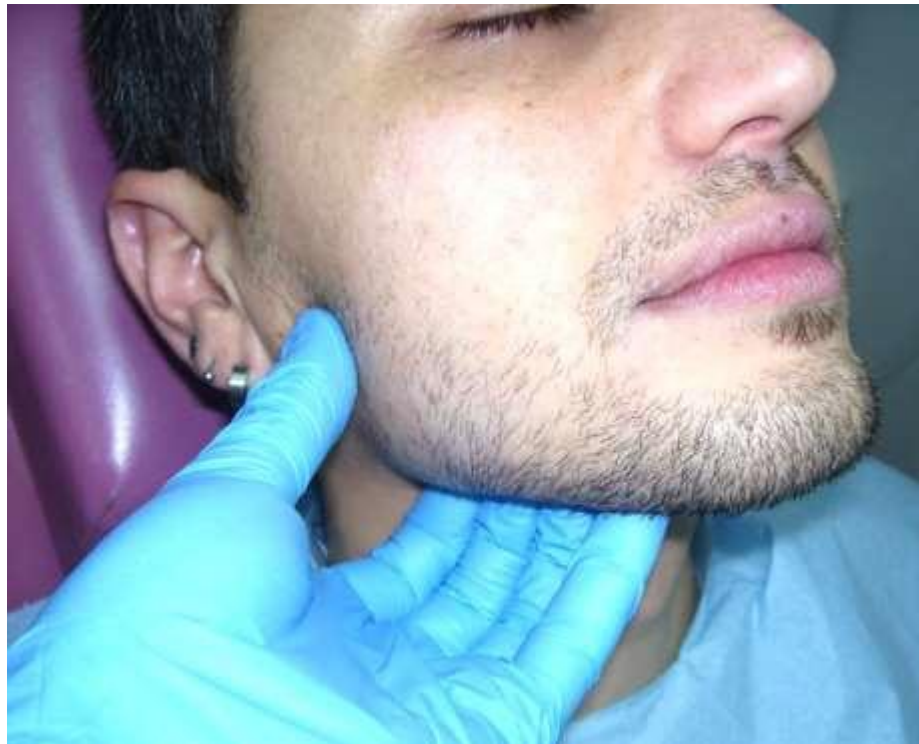

# **Intra-oral examination,**

## **Exam: Lips**

- **Observe the color & its consistency: intra-orally and**
- **externally**
- **Is the vermillion border distinct?**
- **Bi-digitally palpate the tissue around the lips. Check for**
- **nodules, bullae, abnormalities, mucocele, fibroma**

# Exam: Lips



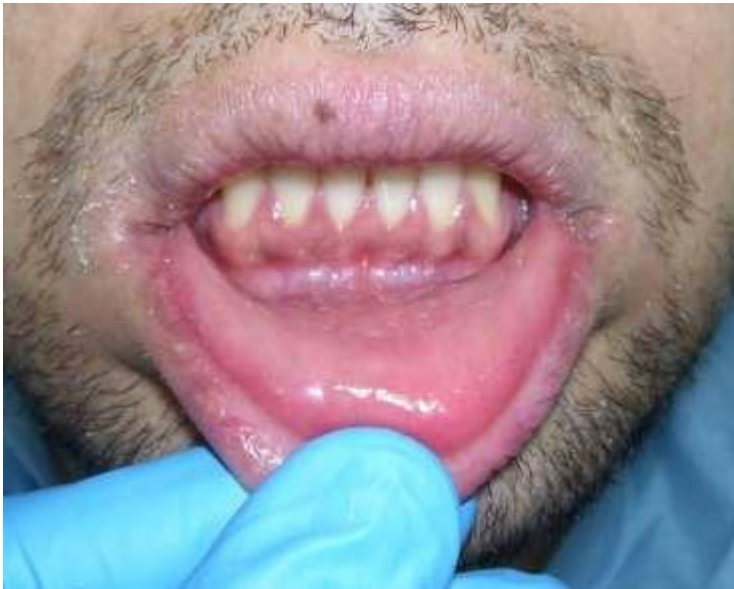

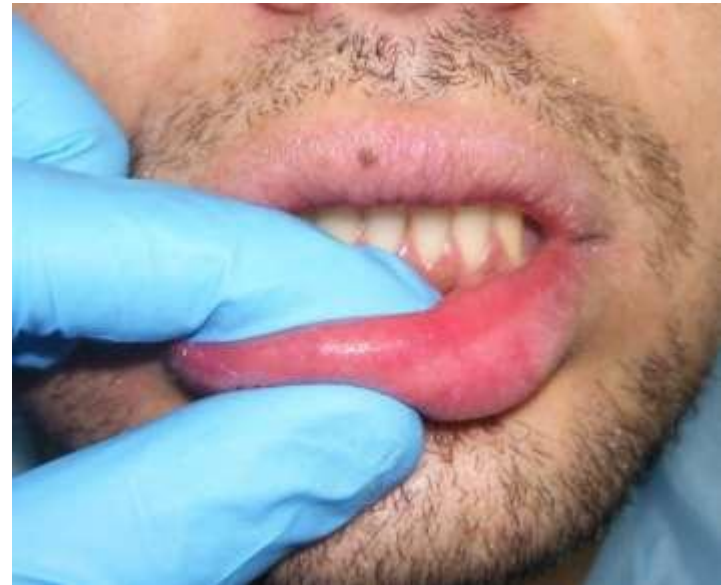

# Exam: Lips

- **Clear mucous filled pockets may be seen on the inner side of the lip (mucocele). This is a frequent, non-pathologic entity which represents a blocked minor salivary gland**



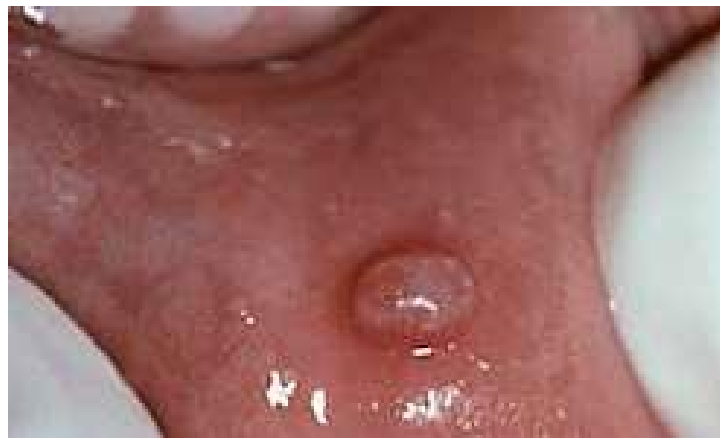

# Exam: Lips

- Evert the lip and examine the tissue
- Observe frenum attachment/tissue tension





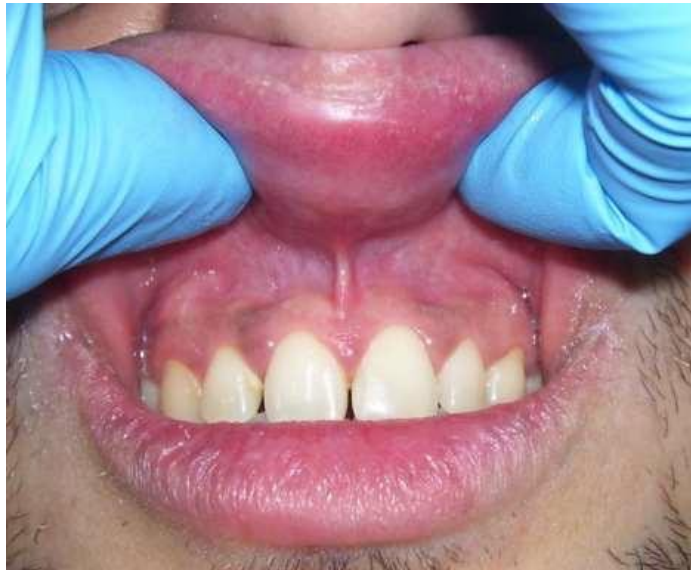

# **Examination: Buccal Mucosa**

- **Observe color, character of the mucosa**
- **Normal variations in color among ethnic groups**
- **Amalgam tattoo**
- **Palpate tissue**
- **Observe Stenson's duct opening for inflammation or signs of blockage**
- **Visualize muscle attachments, hamular notch, pterygomandibular folds**

# Examination: Buccal Mucosa

- Linea alba
- Stenson's duct





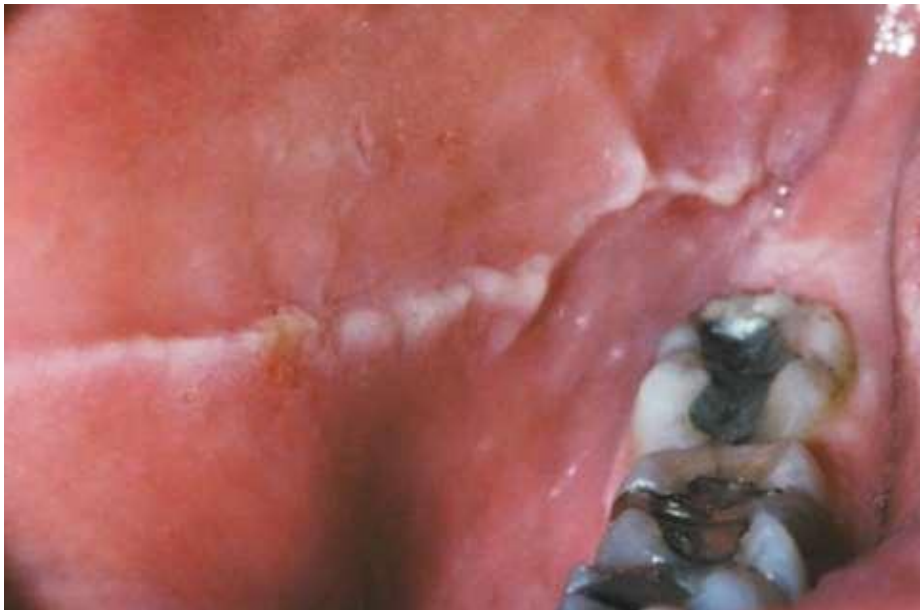

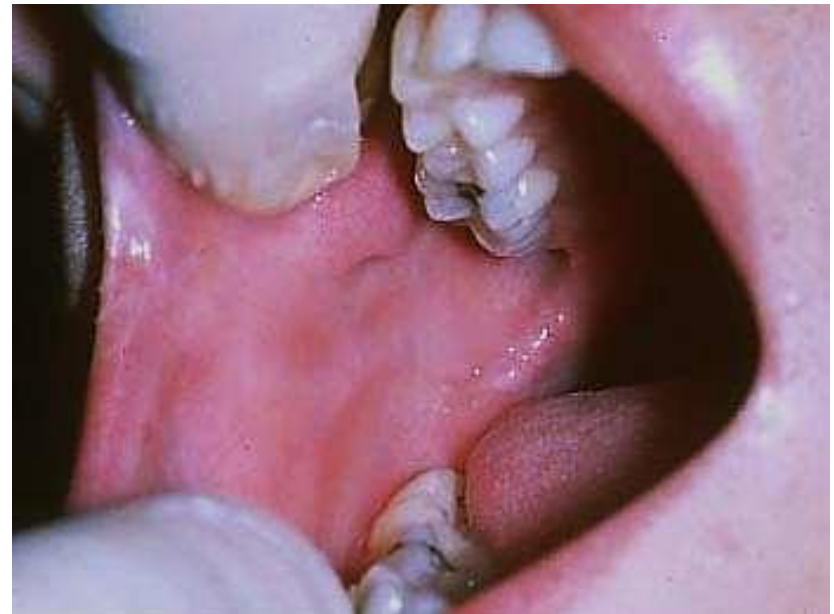

# Examination: Buccal Mucosa

- Lesions – white, red
- Lichen Planus, Leukedema







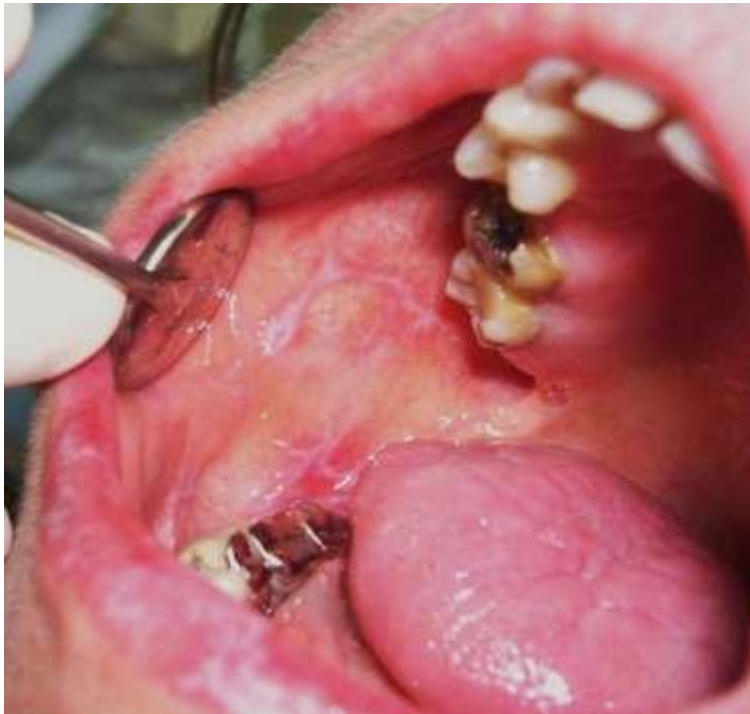

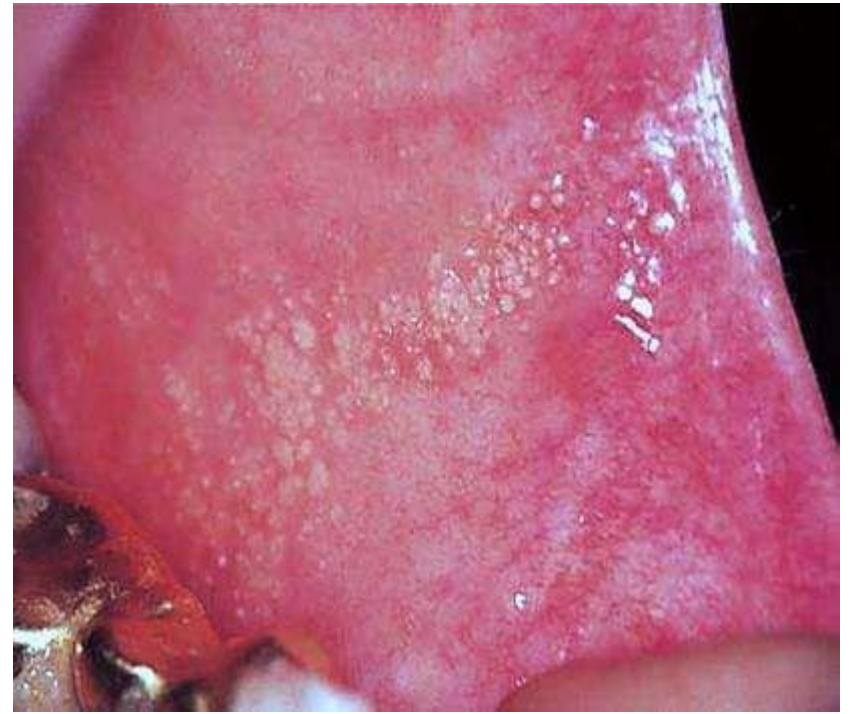

# Gingiva

- **Note color, tone, texture, architecture & mucogingival relationships**

# Gingiva

- How would you describe the gingiva?
- Marginal vs. generalized?
- Erythematous vs. fibrous
- Drug reactions: Anti-epileptic, calcium channel blockers, immunosuppressant



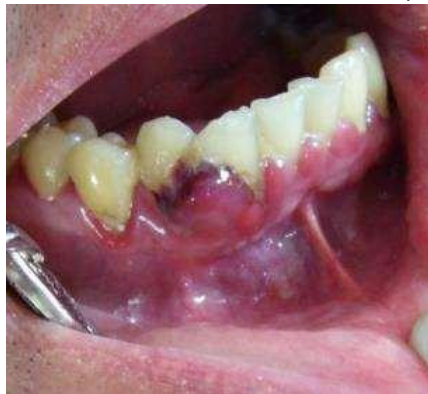

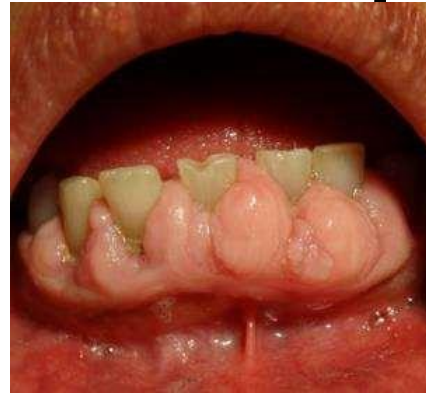

# Exam: Hard palate

- Minor salivary glands, attached gingiva
- Note presence of tori



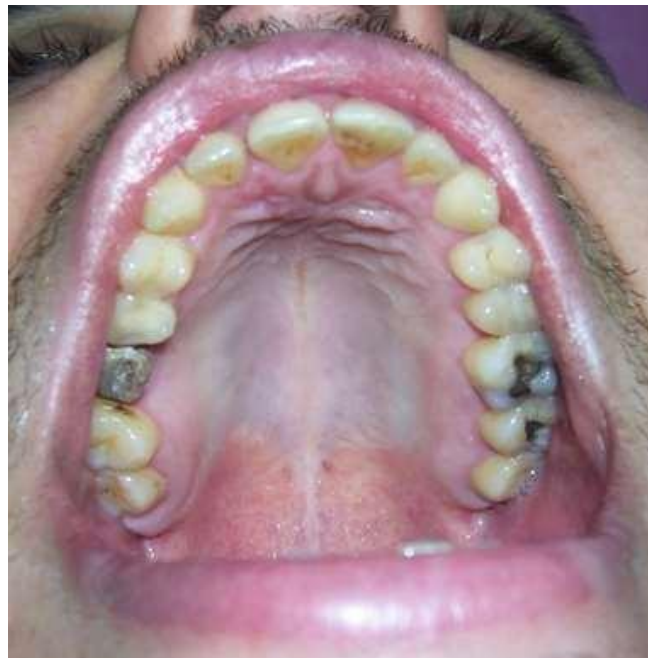

# Nicotine stomatitis (smoker's palate)



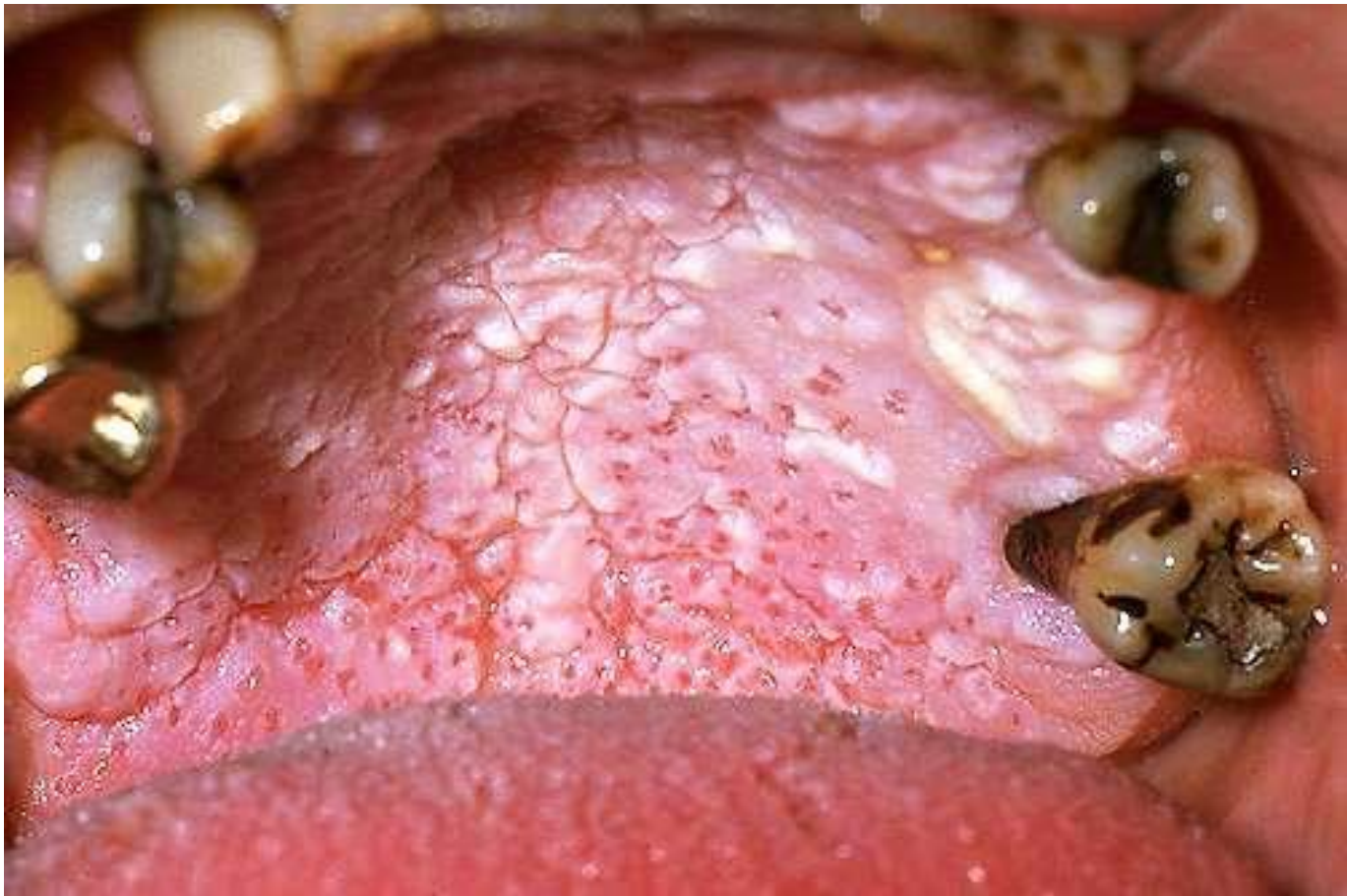

# Oro-nasal communication



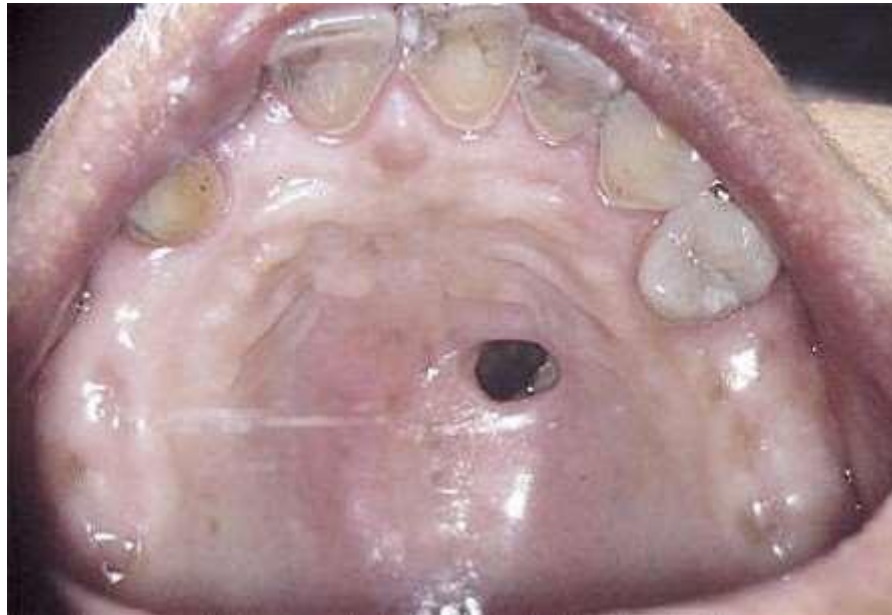

# Ulcerated torus palatinus





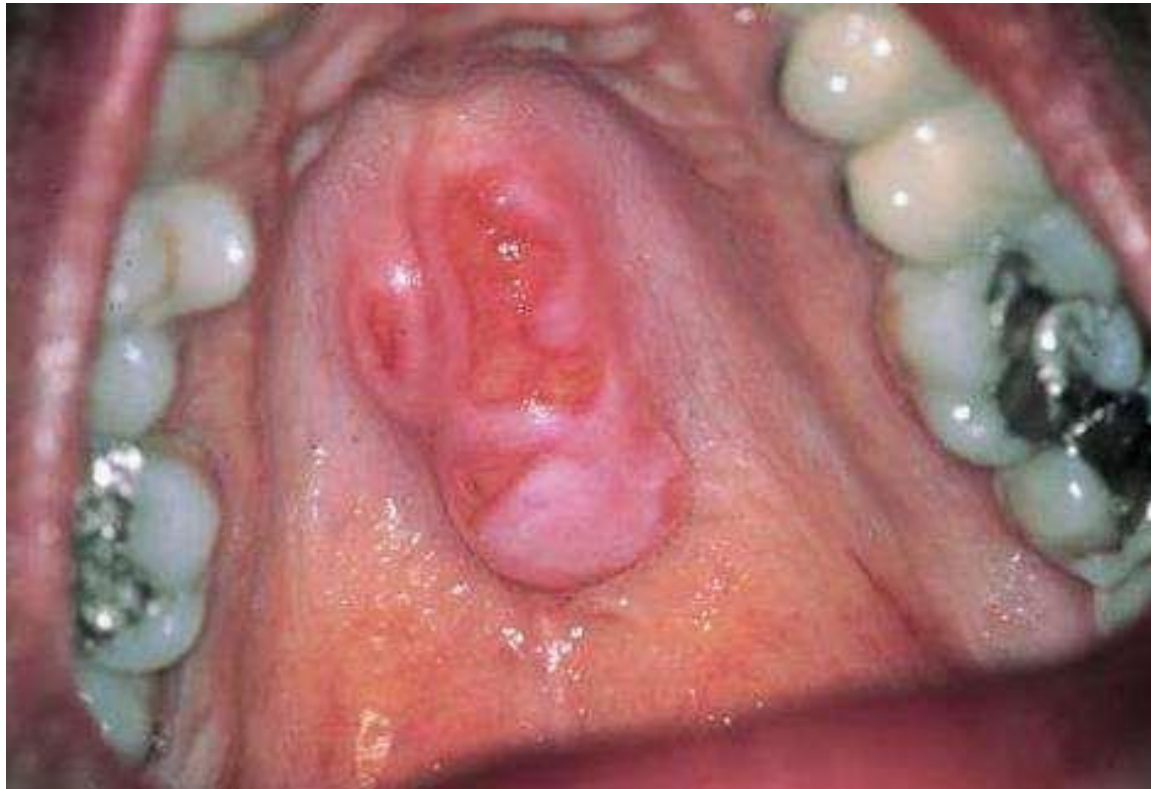

# Exam: Soft palate

- How does soft palate raise upon “aah”?
- Vibrating line, tonsillar pillars, tonsils,
- oropharynx



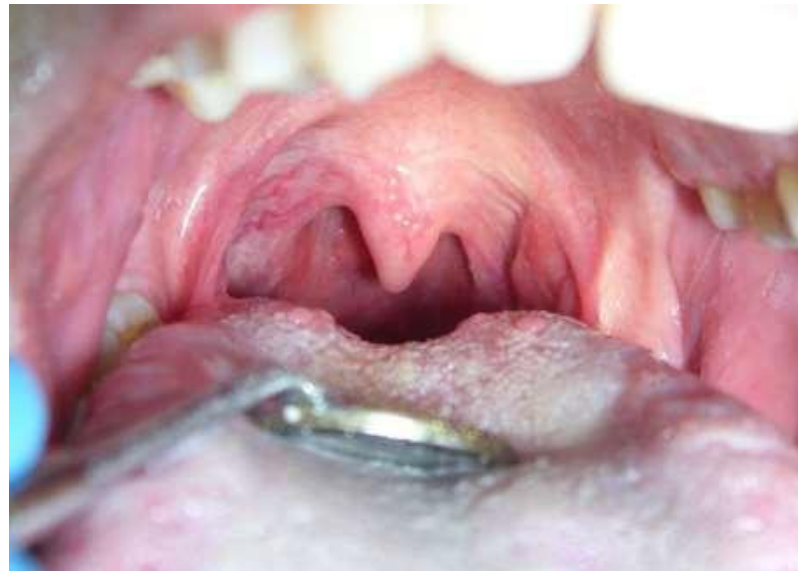

# **Exam: Oropharynx**

- **Color, consistency of tissue**
- **Look to the back, beyond the soft palate**
- **Note occasional small globules of transparent or pink opaque tissue which are normal and may include lymphoid tissue**



# Exam: Oropharynx





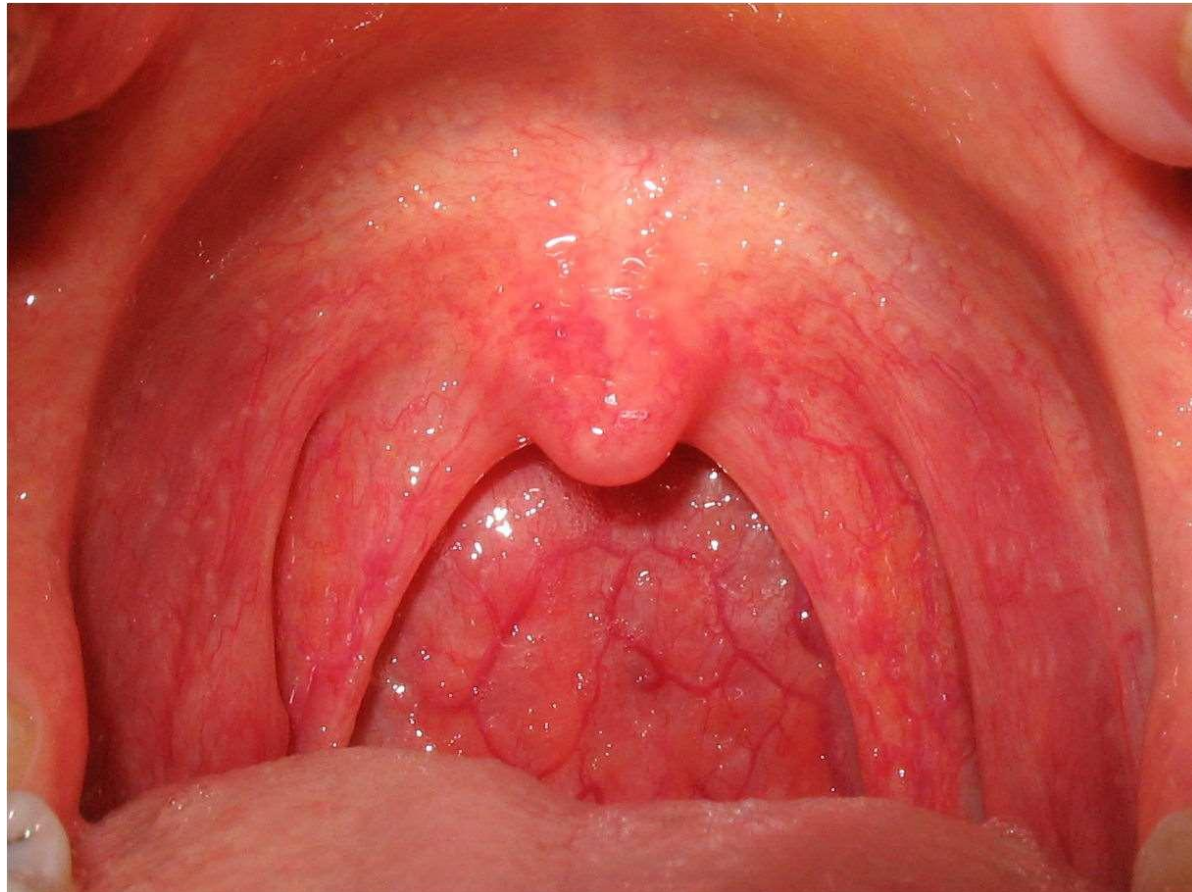

# Exam: Tonsils

- Tucked in at base of anterior & posterior tonsillar pillars
- Globular tissue that has “punched out” appearing areas
- Regresses after adulthood
- May see white “orzo rice like” or “torpedo” shaped white concretions within the tissue



# **Exam: Tongue**

- **The tongue and the floor of the mouth are the most common places for oral cancer to occur**
- **It can occur other places; so visualize all areas**
- **You may observe:**
- **Circumvalate papillae, epiglottis**

# Exam: Tongue



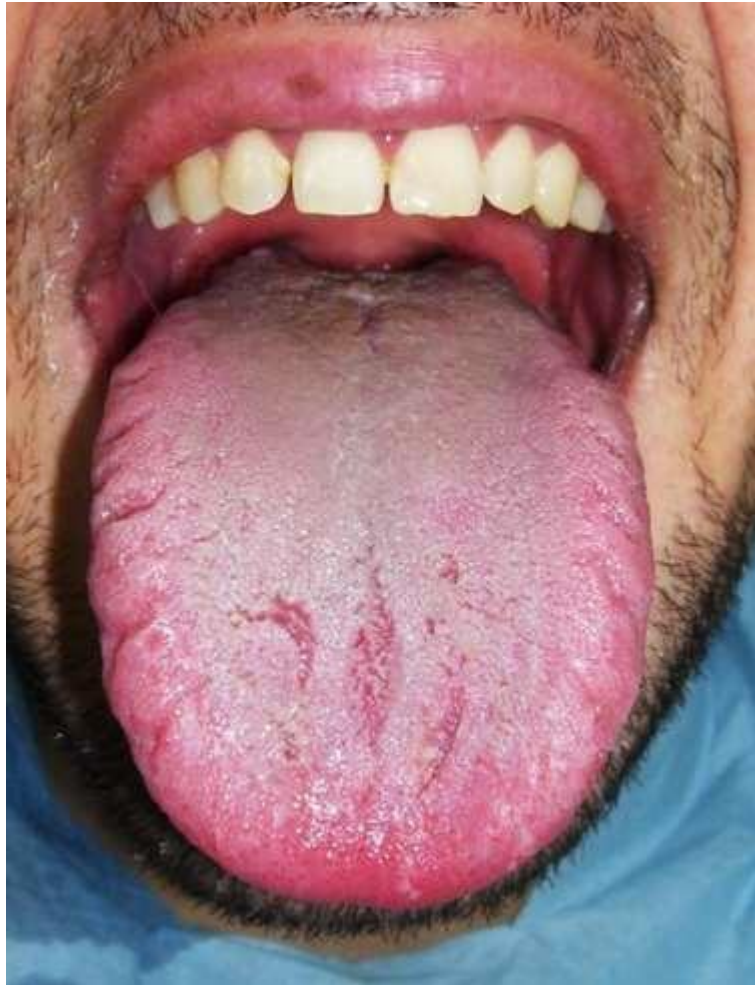

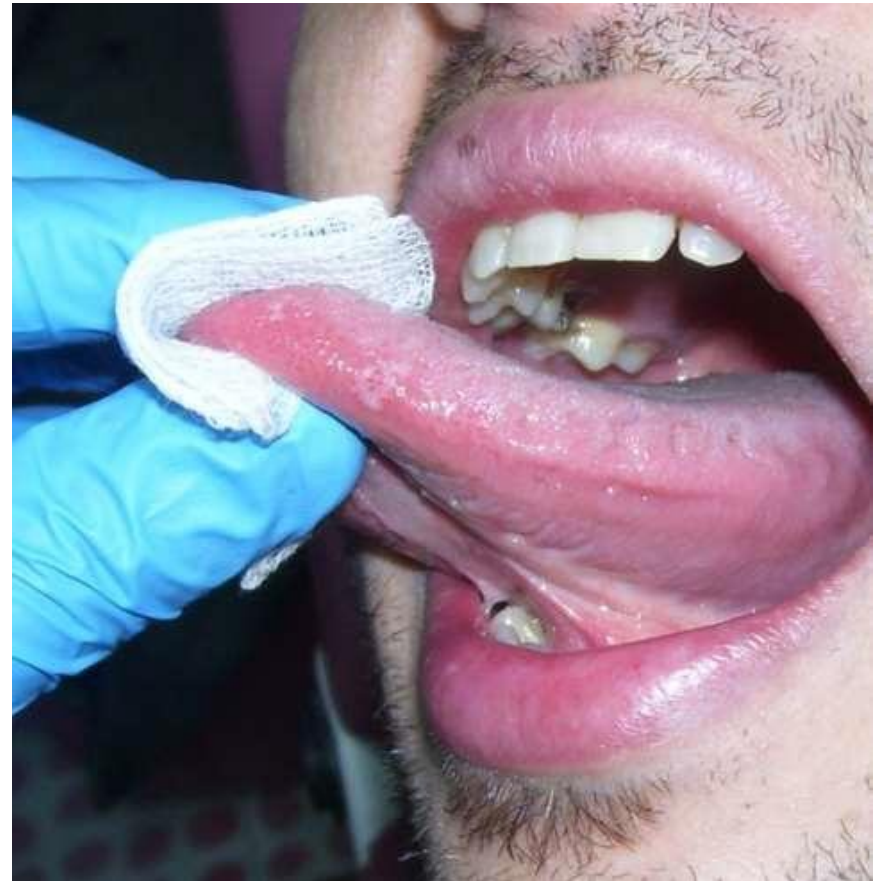

# Exam: Tongue

- You may observe lingual varicosities





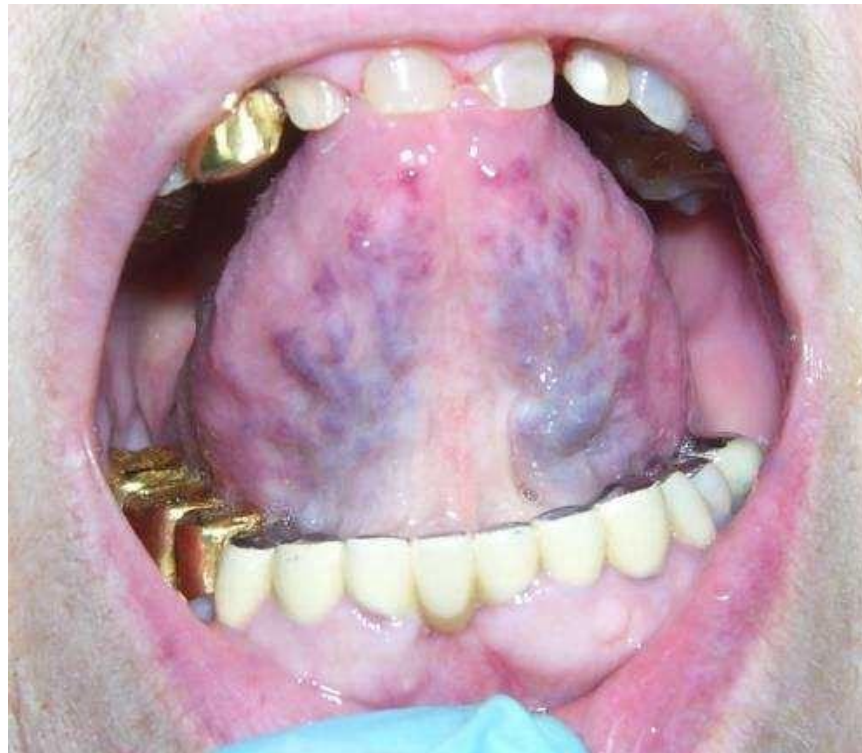

# Exam: Tongue

- You may observe geographic tongue



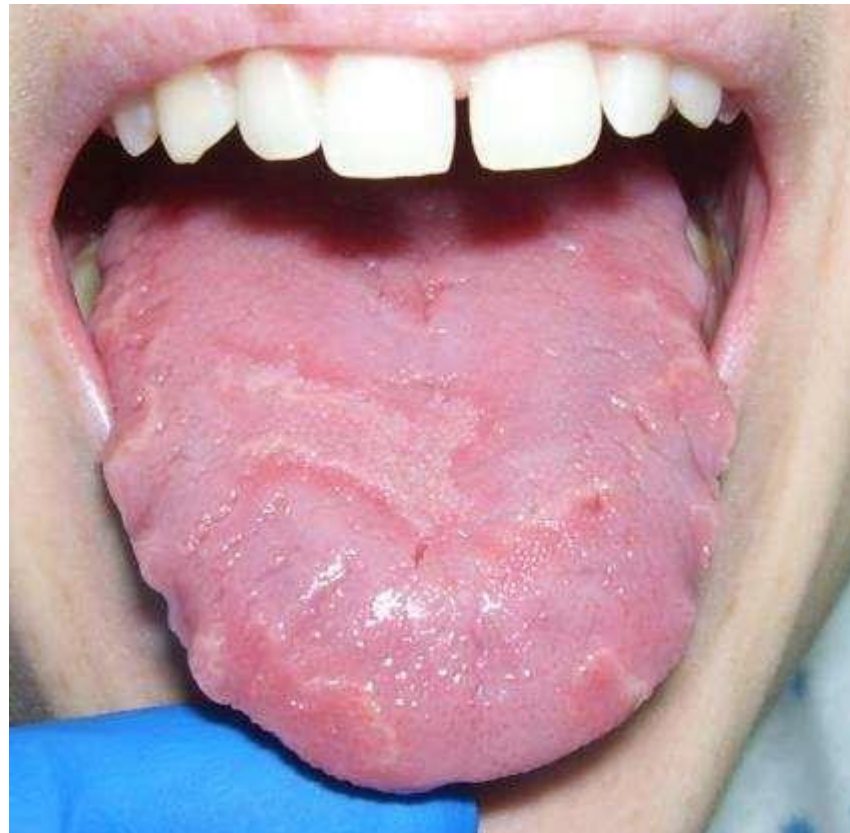

# Exam: Tongue

- You may observe oral cancer





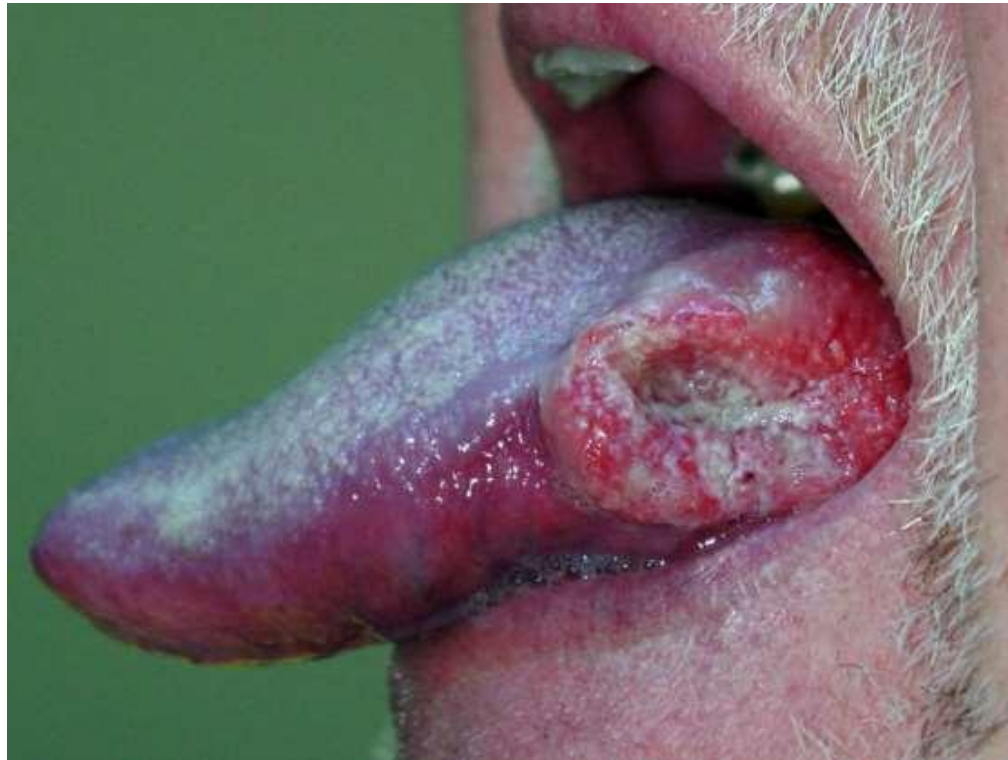

# **Exam: Floor of mouth**

- **Visualize, palpate - bimanually**
- **Wharton's duct**
- **Must dry to observe**
- **Does “lesion” wipe off ?**
- **Where are the two most likely areas for oral cancer?**
- **lateral border of the tongue**
- **Floor of mouth**



# Palpation of the floor of the mouth



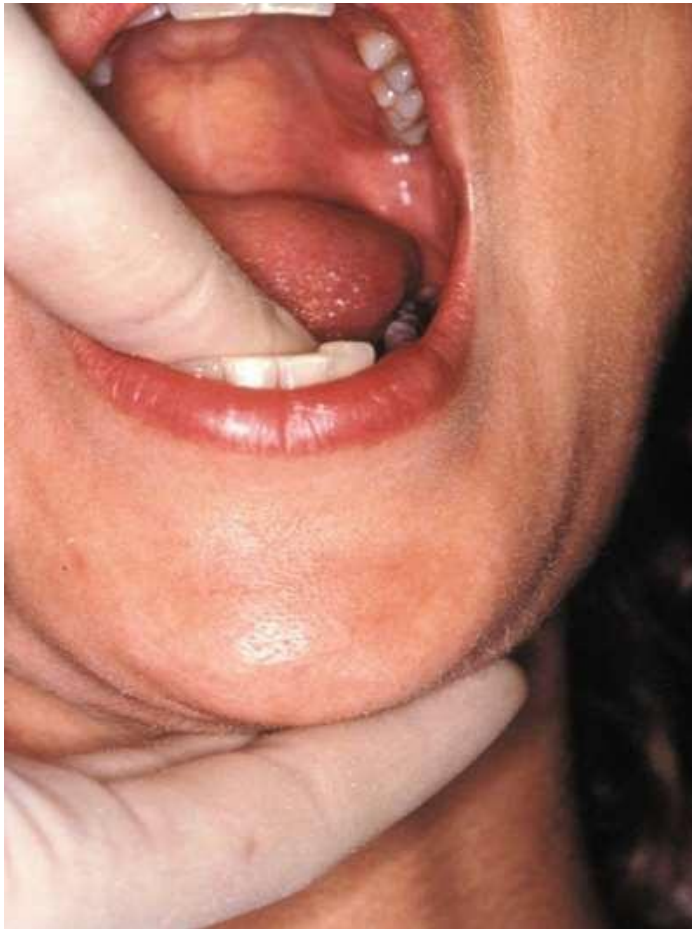

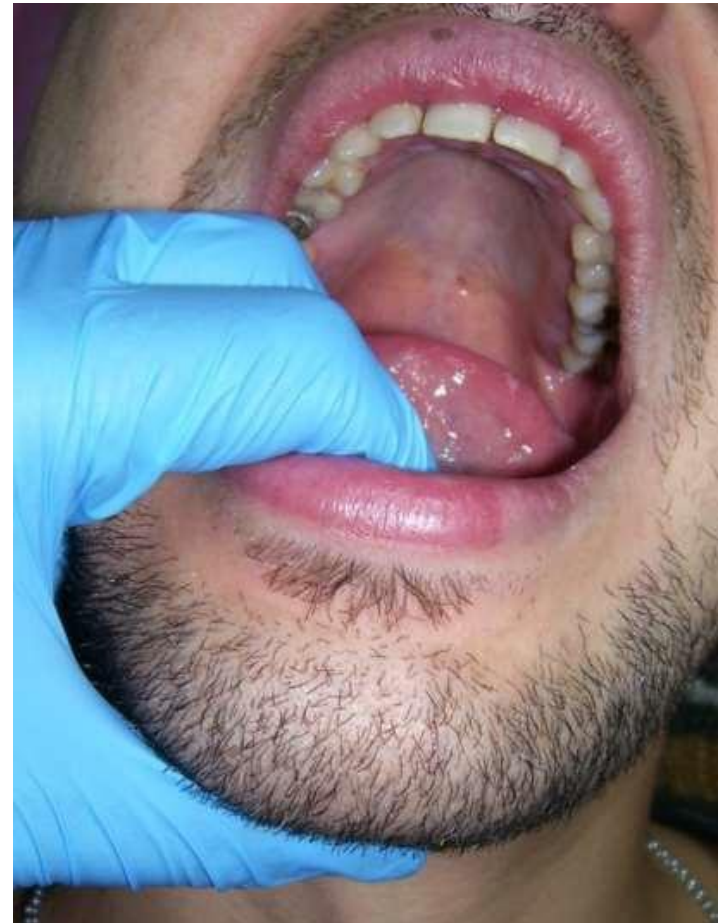

# “Ranula”





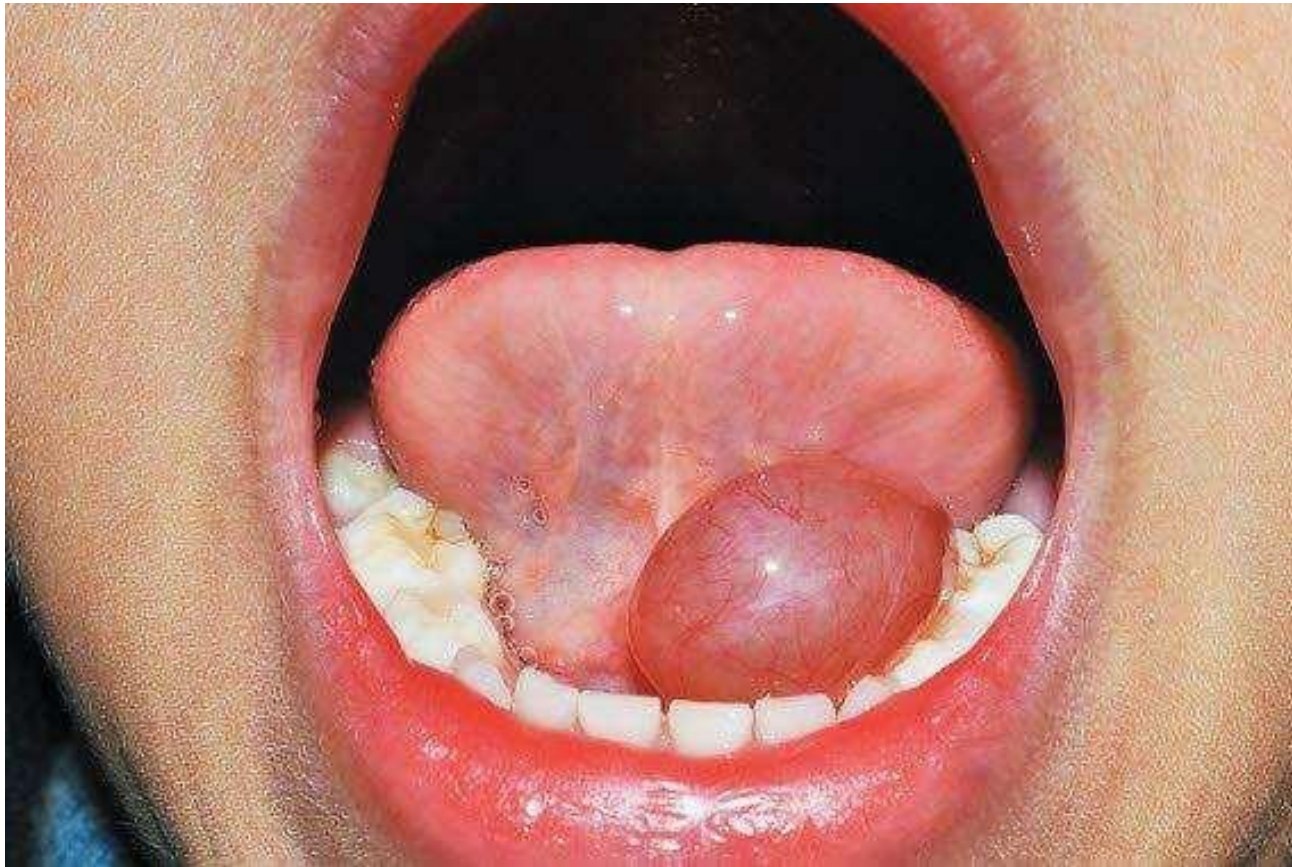

# **BLOOD INVESTIGATIONS**

- **These can detect abnormalities such as**
- **Infection**
- **Anaemia**
- **Allergies**

# Blood investigation helps in diagnosing

- Leukopenia
- Thrombocytopenia
- Myeloma
- Anemia \*Iron deficiency

Aplastic

Sickle cell anemia

Thalassemia

- Acute and Chronic leukemia
- liver disease
- Myxedema
- Diabetes

# COLLECTION OF BLOOD SAMPLE




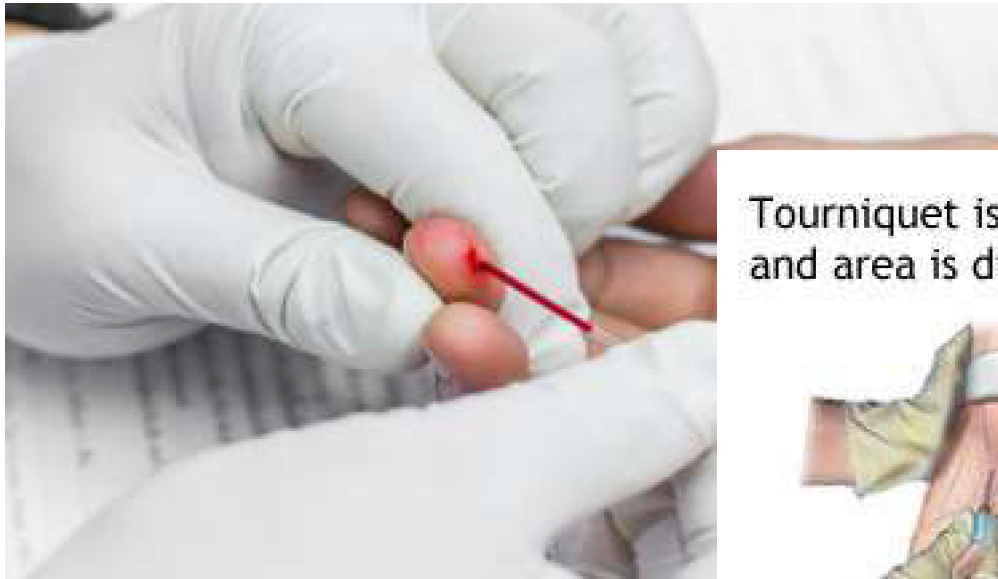

Tourniquet is applied  
and area is disinfected



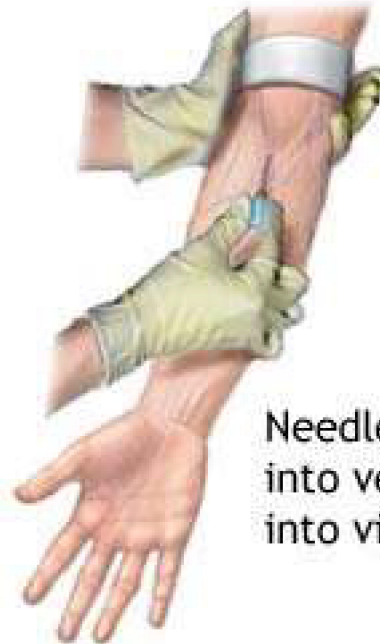

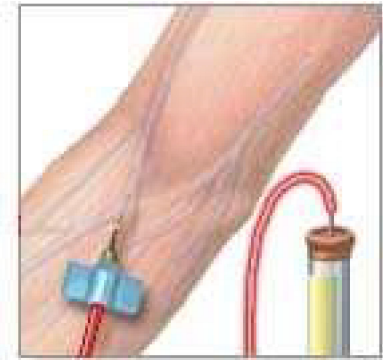

Needle is introduced  
into vein, blood is drawn  
into vial and analyzed



- 
- **WBC count**
  - **•Differential**
  - **Leukocyte count**
  - **•RBC count**
  - **•Hemoglobin**
  - **•Hematocrit**
  - **•Erythrocytes indices**
  - **•Platelet Count**
  - **•Bleeding time**
  - **•Capillary Fragility Test**
  - **•Clotting Time**
  - **•Erythrocyte Sedimentation Rate**



# WBC

- White blood cell count (WBC or leukocyte count)
- WBC differential count



# RBC

- Red blood cell count (RBC or erythrocyte count)
- Hematocrit (Hct)
- Hemoglobin (Hbg)
- Mean corpuscular volume (MCV)
- Mean corpuscular hemoglobin (MCH)
- Mean corpuscular hemoglobin concentration (MCHC)





# PLATELET

- Platelet count




# Other investigation

- Cytological examination
- Biopsy
- bacteriological




# CLASSIFICATION OF ORAL DISEASES


- Based on etiology: viral, traumatic
- Based on the pathological process involved: inflammatory, neoplastic
- Based on symptoms: recurrent, painful conditions, tumorous conditions
- Based on clinical appearance of lesions: ulcerative, vesicular, erosive
- Based on origin: developmental, acquired




At the department of hospital dentistry MMSI used in teaching and clinical work following classification of diseases of the oral mucosa.

- I. Traumatic injuries (mechanical, chemical, physical), namely traumatic erythema, erosion, ulcers, leukoplakia, nicotine leukokeratoz, actinic cheilitis, radiation, chemical damage, etc.

- 
- II. Infectious diseases:
  - 1) viral (herpetic stomatitis, herpes zoster, foot and mouth disease, viral warts, influenza);
  - 2) necrotizing stomatitis Vincent;
  - 3) bacterial infections (strep stomatitis, pyogenic granuloma, shankriformnaya pyoderma, tuberculosis, etc.);
  - 4) venereal diseases (syphilis, gonorrheal stomatitis);
  - 5) fungal infections (candidiasis, actinomycosis, etc.).

- 
- III. Allergic diseases (angioedema, allergic stomatitis, cheilitis and glossitis, drug stomatitis, glossitis, cheilitis, erythema multiforme, chronic recurrent aphthous stomatitis, etc.).
  - IV. Changes in the oral mucosa at the exogenous intoxications.
  - V. Changes in the oral mucosa in some systemic diseases, and metabolic diseases (hypo-and avitaminosis, endocrine, gastrointestinal tract, cardiovascular system, blood system, nervous system, collagen).

- 
- VI. Changes in the oral mucosa with dermatoses (pemphigoid, dermatitis herpetiformis Duhring, lichen planus, lupus erythematosus).
  - VII. Anomalies and distinct diseases language (wrinkled, diamond, desquamative, etc.).
  - VIII. Self cheilitis (granular, exfoliative, etc.).
  - IX. Precancerous (obligate and facultative) and tumors (benign and malignant).